



MR Imaging of the Wrist and Hand

William B. Morrison MD
Thomas Jefferson University Hospital

MRI of the Wrist

- Occult fracture
- Ganglion Cyst
- Tumor
- Ligament tear
- Avascular necrosis
- Arthritis
- Tendon Pathology
- Nerve Impingement
- Infection

Occult fracture

-Not visible on initial radiographs

-follow-up xray, CT

-MRI:

- MRI very sensitive for dx
- Use T2fs / STIR to detect
- Use T1 to DDx fx vs. bone bruise
- Determine extent of injury
- Osseous, soft tissue
- can dx alternate cause of pain



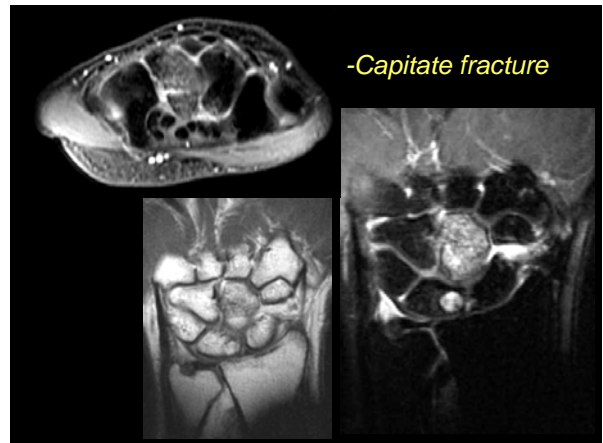

-Distal radial fracture



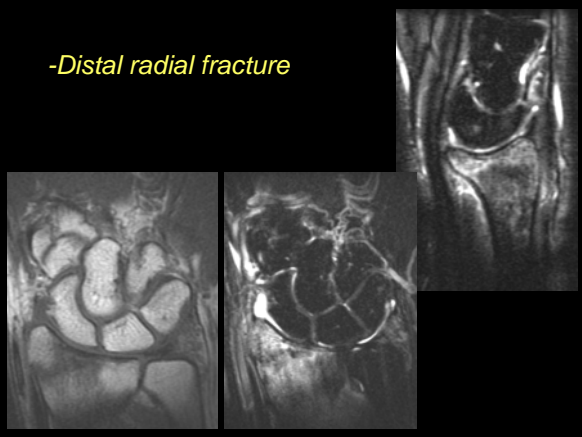

-Occult scaphoid Fracture NBA player

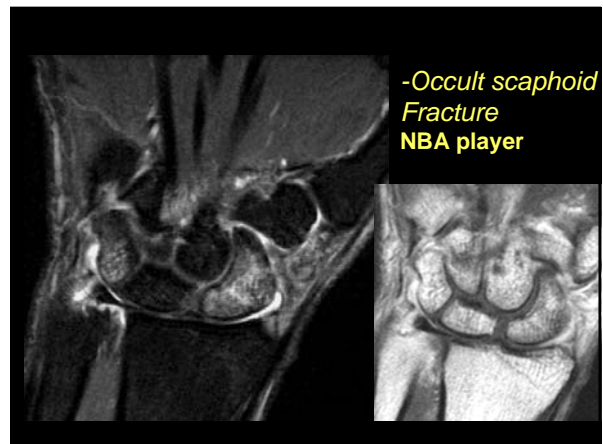

Ganglion Cyst

- Common at wrist, esp. dorsal
- May simulate mass, or may be occult source of pain if small or deep
- Joint >> tendon sheath
- MRI:
 - Lobulated
 - Fluid signal
 - Rim-enhancement
 - May indicate underlying ligament tear

Ganglia: Common Locations

- Dorsal
 - Deep to tendons
 - Adjacent to lunate/capitate joint
 - Weak area of capsule
 - Extends around dorsal intercarpal ligament
- Volar
 - Radial aspect off radioscaphoid joint
 - Adjacent to radial artery – may be confused for vessel / aneurysm
- Other areas
 - Into carpal tunnel
 - Off tendon sheaths

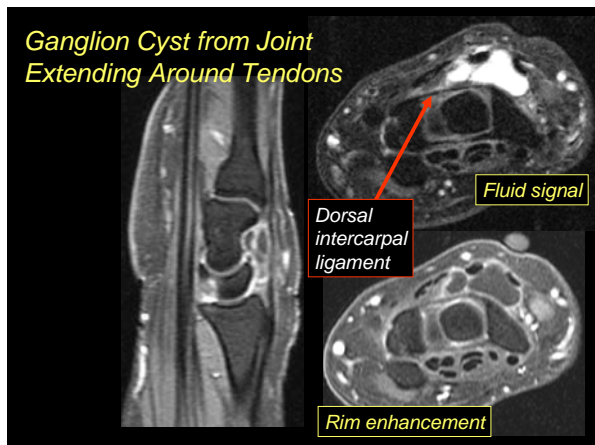

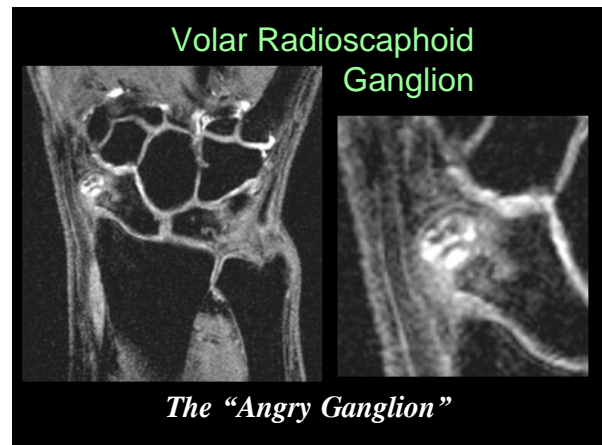

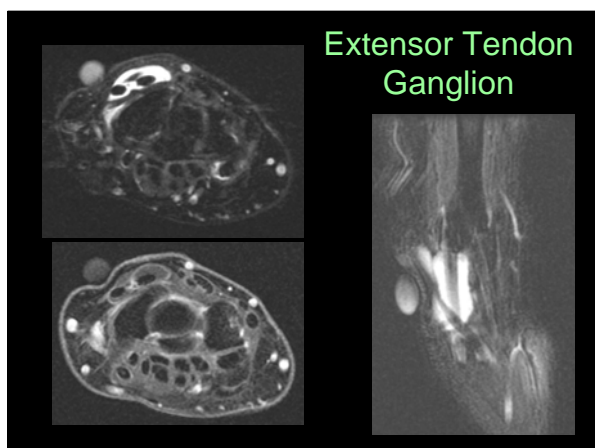

Tumor

- MRI may help DDx:
 - Malignant / benign lesion vs. ‘pseudomass’
- **Most soft tissue ‘masses’ are benign lesions with characteristic MRI features**
 - Lipomas
 - Ganglion cysts
 - Hemangiomas / vascular malformations
 - Giant cell tumor of tendon sheath
- **Osseous lesions**
 - Radiographs important for DDx
 - MRI: solid vs. cystic (esp w contrast)

-Lipoma

Fat signal
No internal complexity



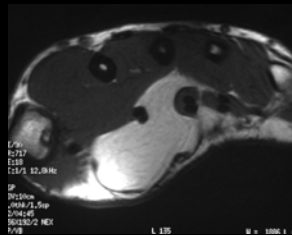

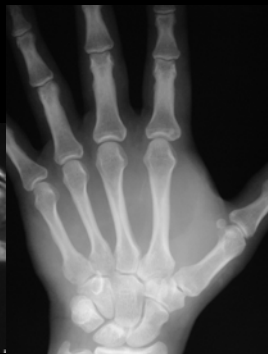

-Giant cell tumor of tendon sheath (GCTTS)

Location: tendon sheath
Signal: low T1, T2

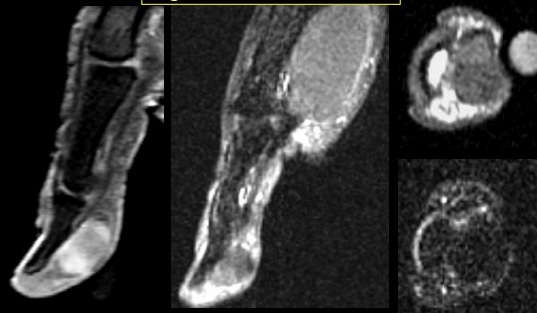

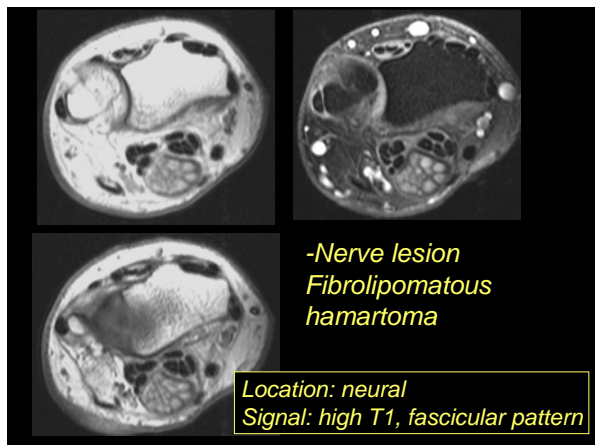

-Nerve lesion
Fibrolipomatous
hamartoma

Location: neural
Signal: high T1, fascicular pattern

-Glomus tumor

Location: distal digit
Signal: 'light bulb' on T2, Gd



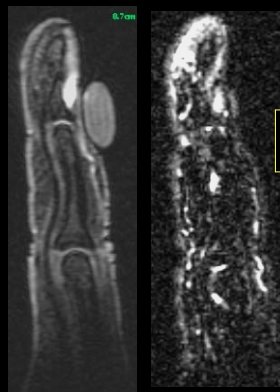

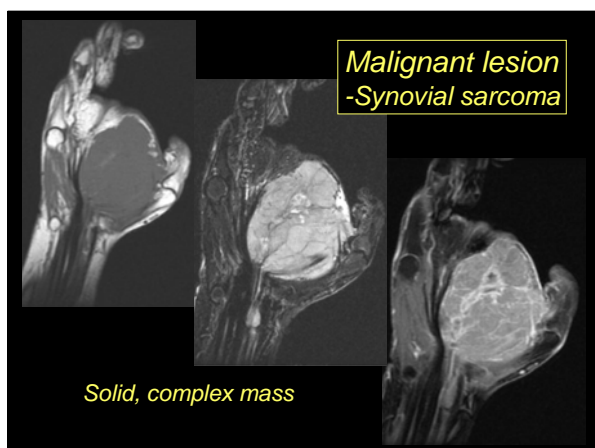

Malignant lesion
-Synovial sarcoma

Solid, complex mass

"Pseudomass" -Accessory muscle



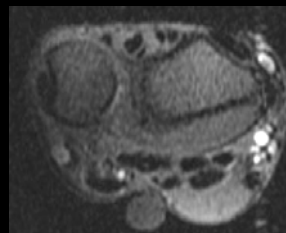

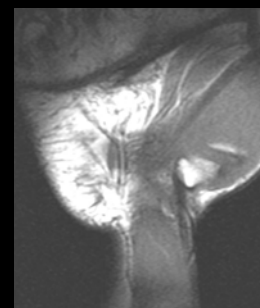

Characteristic locations
e.g., palmaris longus
Signal: same as muscle



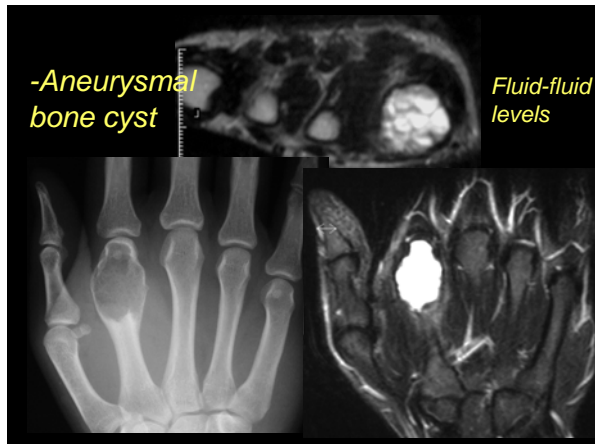

Ligament tear

-Intrinsic ligaments

- Scapholunate
- Lunatotriquetral
- Triangular fibrocartilage complex
 - central (radial aspect)
 - peripheral (ulnar side)

-MR arthrography

- Increases accuracy for dx of tear

Triangular Fibrocartilage "Complex" (TFCC) Anatomy

- Triangular fibrocartilage
- Dorsal and volar radioulnar ligaments
- Ulnar-triquetral ligament
- Meniscal homologue
- ECU sheath



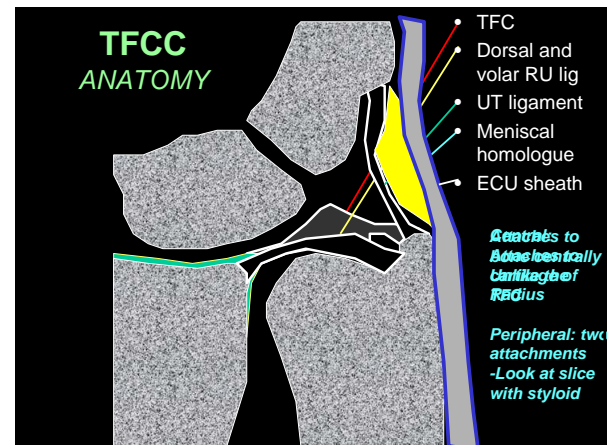

TFCC - perforation



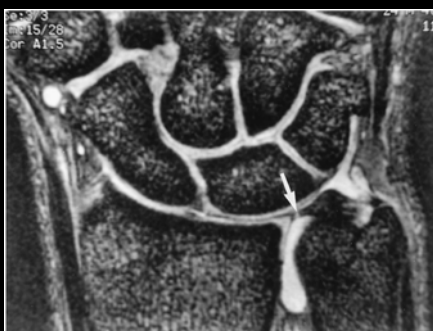

Perforations may not be clinically significant

Central TFCC Tear



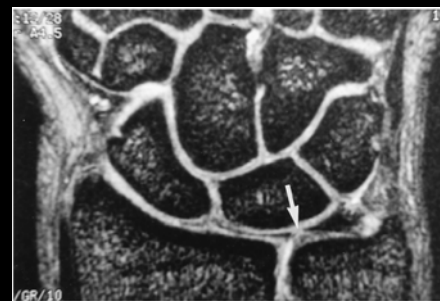

-Peripheral TFCC tear



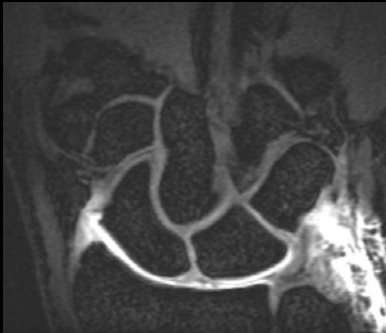

Peripheral TFCC Tear / LT Tear



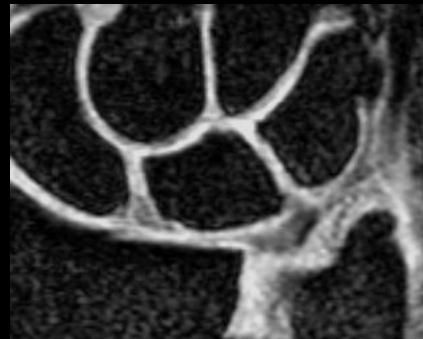

ECU Subluxation / Peripheral TFCC Tear



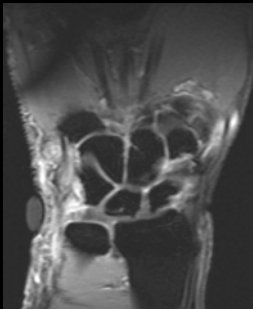

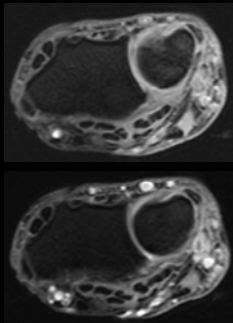

ECU Tenosynovitis / Peripheral TFCC Tear



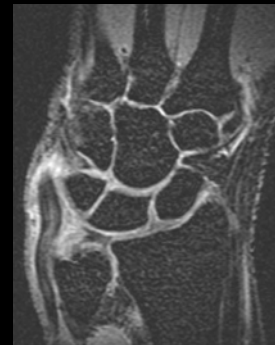

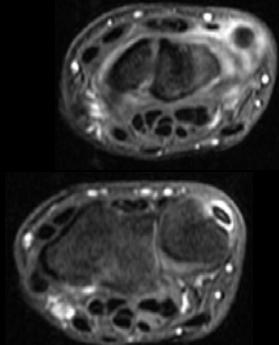

Ulnar-lunate Abutment



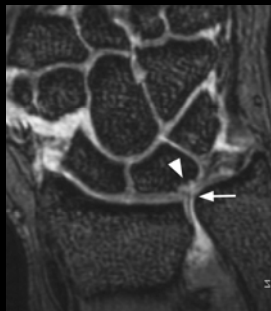

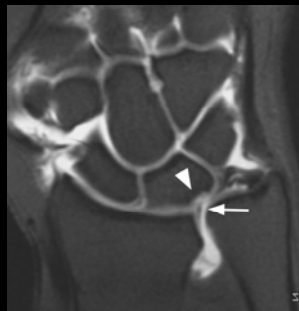

Indirect Arthrogram – tear of central TFC with ulnar-lunate abutment



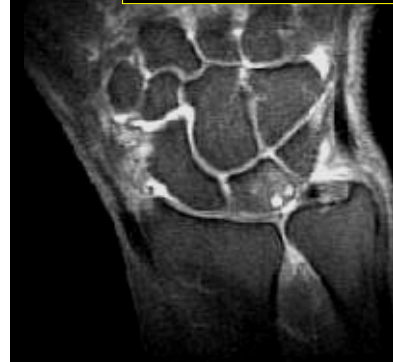

-Positive ulnar variance

-Cystic change in lunate

-TFCC tear

Scapholunate and Lunatotriquetral Ligaments DORSAL AND VOLAR BANDS

These bands are more mechanically important than central membrane



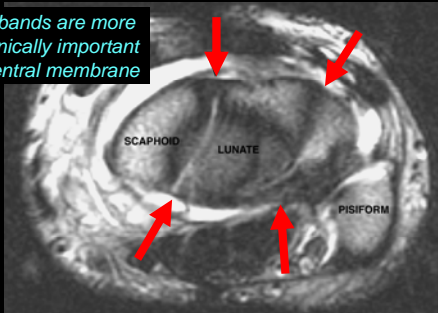

Scapholunate Ligament Tear



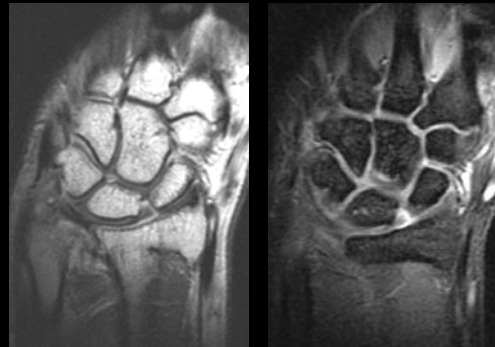

Direct MR arthrogram – scapholunate tear



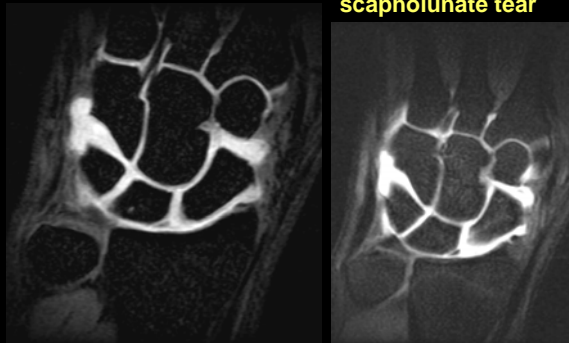

SL or LT tear
can cause carpal
malalignment

Dorsal tilt of lunate
(DISI deformity)

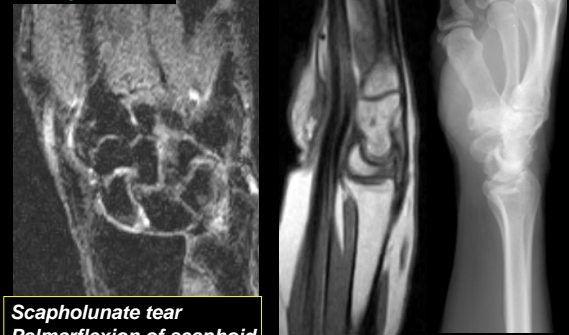

Scapholunate tear
Palmarflexion of scaphoid

Scapholunate advanced collapse
(SLAC wrist)

DISI deformity

Proximal migration of capitate
Carpal osteoarthritis



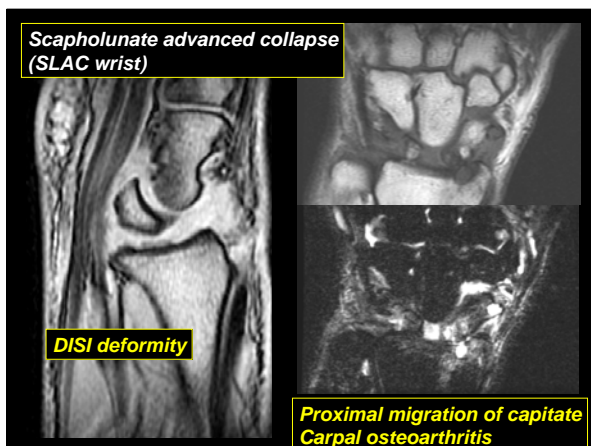

Radiographic progression Of SLAC

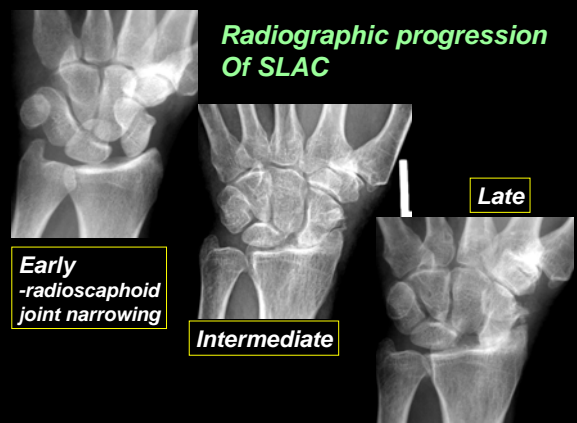

Early
-radioscaphoid
joint narrowing

Intermediate

Late

SLAC wrist



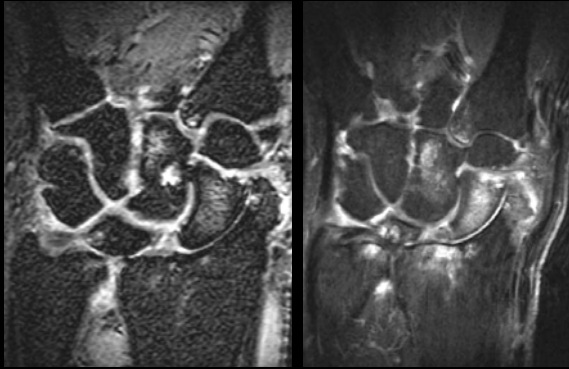

SLAC secondary to rheumatoid arthritis

Inflammatory arthropathies can cause intrinsic ligament tears



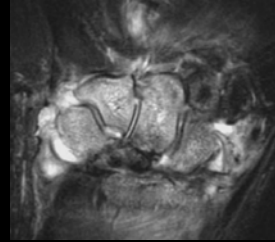

Extensive synovitis
Marrow edema



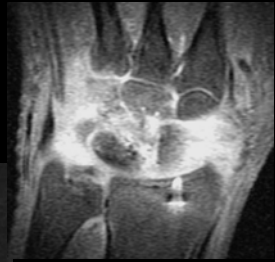

Lunatotriquetral Ligament Tear



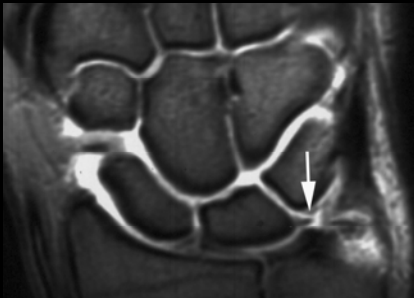

Lunatotriquetral ligament tear



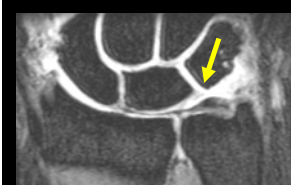

Lunate may tilt in palmar direction along with scaphoid (VISI)

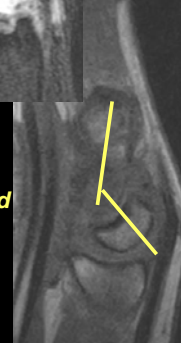

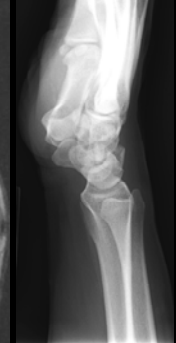

Avascular necrosis



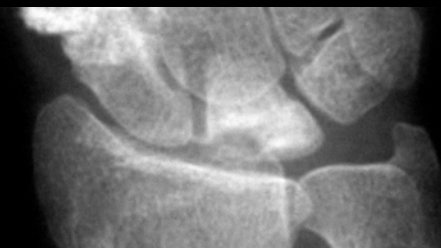

-Lunate (negative ulnar variance)
-Scaphoid (fracture)
Progression: density, fracture, collapse, OA

-Kienbock's disease



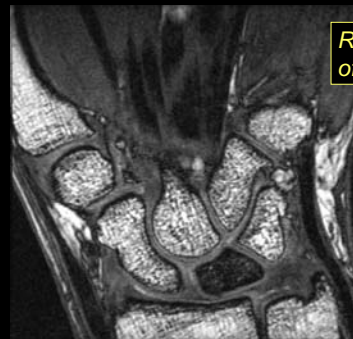

Replacement of fat signal c/w AVN



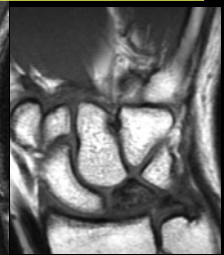

-Scaphoid fracture with AVN of the proximal pole



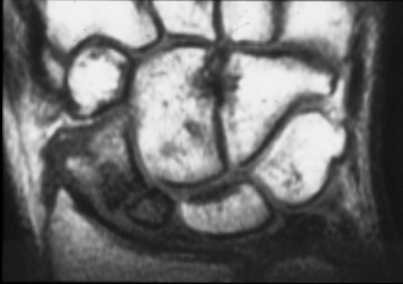

"SNAC" Wrist

Scaphoid Nonunion Advanced Collapse



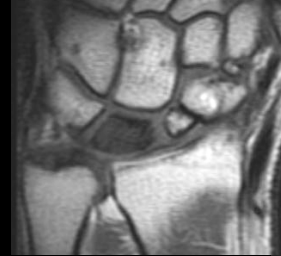

*-Scaphoid nonunion
-Humpback deformity
-Acts like an SL lig tear
-Radiocarpal OA
... and AVN lunate*



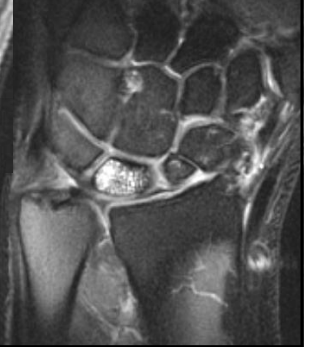

Arthritis

-Osteoarthritis

- Subchondral cysts cartilage loss, spurs
- Distribution depends on etiology
- Trauma, instability, predisposing factors

-Inflammatory arthropathies

- Classic: rheumatoid arthritis
 - Carpus, MCPs
 - Diffuse involvement
 - Synovitis, erosions

-Scapholunate Advanced Collapse (SLAC)



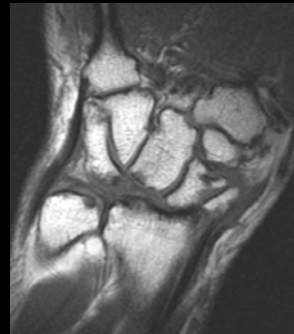

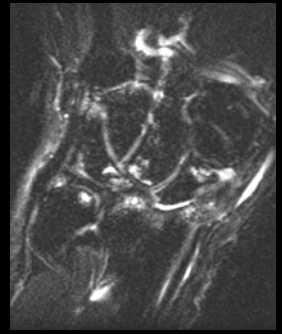

-Type 2 lunate with secondary OA



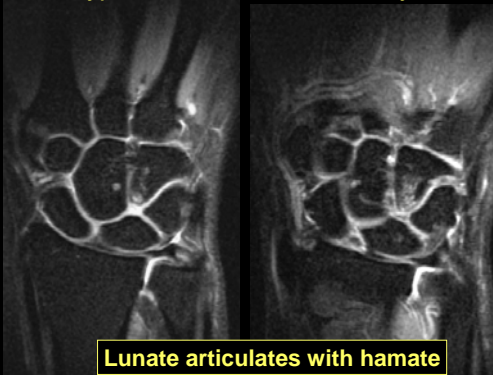

Lunate articulates with hamate

Rheumatoid Arthritis

Marked synovial proliferation



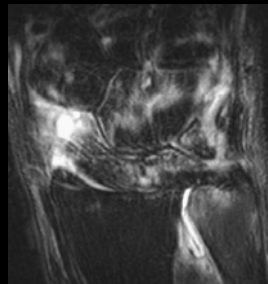

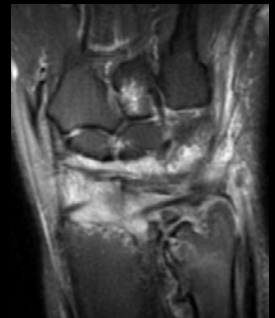

Rheumatoid Arthritis

MRI can monitor activity, response to Tx



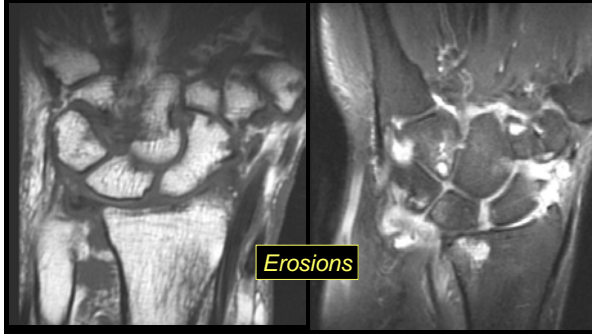

Rheumatoid Arthritis

Tenosynovitis in multiple sheaths suggests an Inflammatory arthropathy



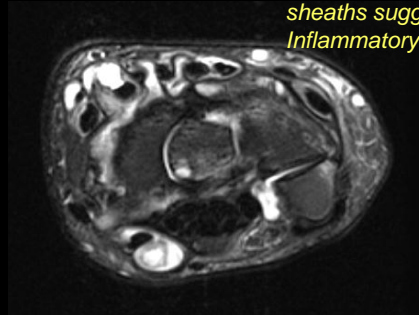

Tendon Pathology

- Tenosynovitis
- Tendon tear
- Pulley lesions

Extensor Tendons

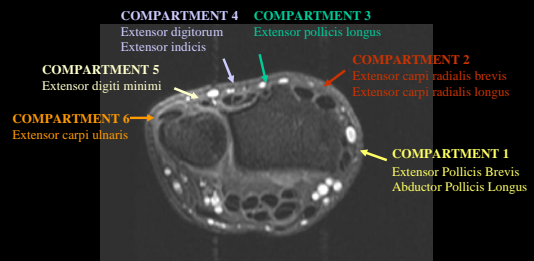

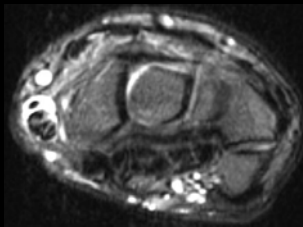

DeQuervain's Tenosynovitis
1st EXTENSOR COMPARTMENT

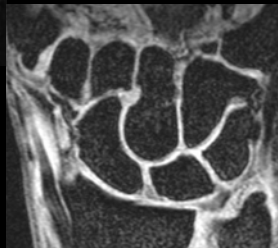

Inflammation at distal forearm at crossing point of first and second extensor compartments

Intersection syndrome



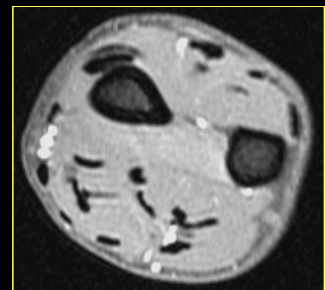

Complete Tear – Extensor Tendon



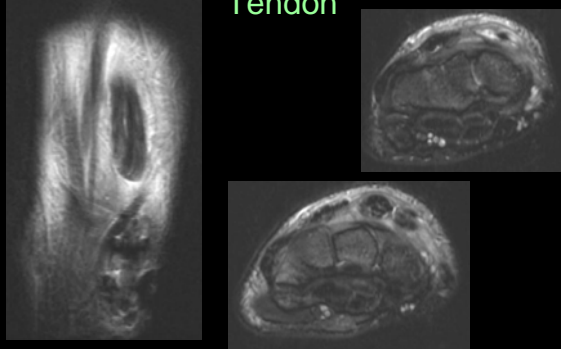

Partial Tear – Flexor Carpi Radialis



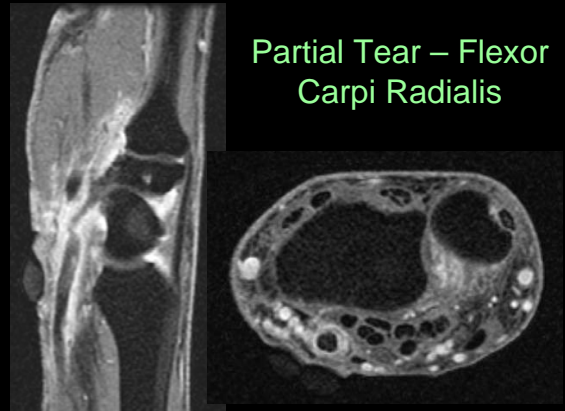

Longitudinal Tear



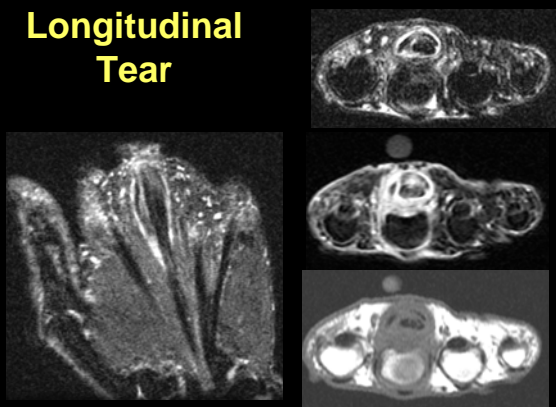

-Chronic
extensor tendon
tear



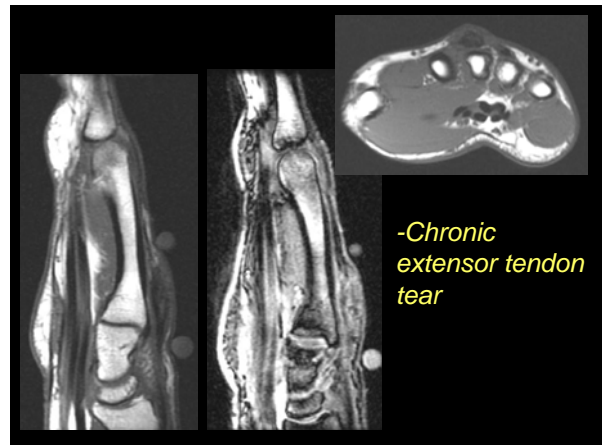

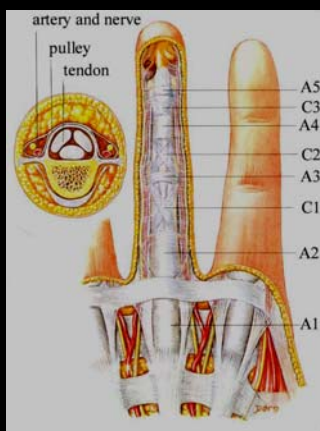

Pulley Injuries

A series of pulleys surround the flexor tendons keeping them apposed to bone

Tear due to chronic overuse, esp in rock climbers

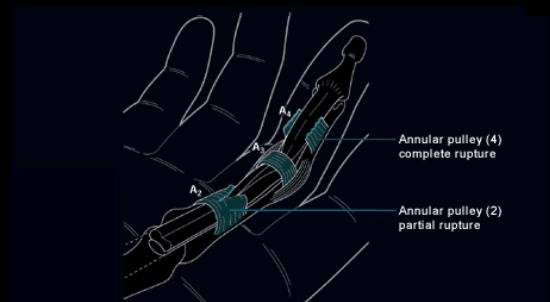

A2 and A4 pulleys are most commonly injured



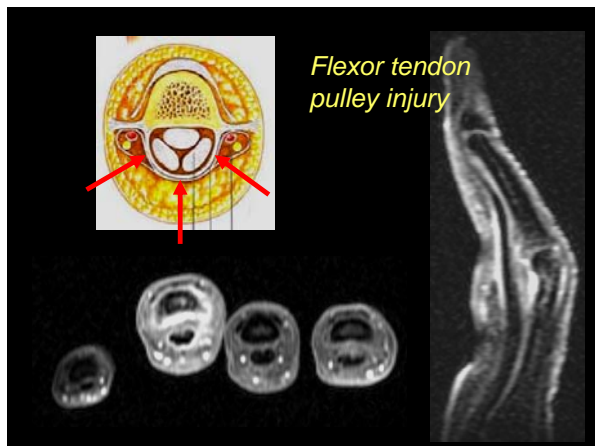

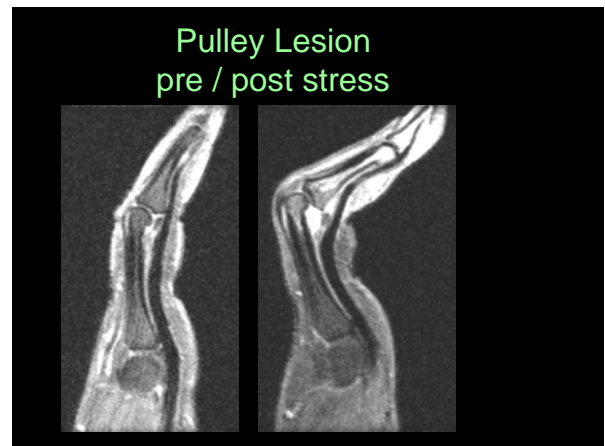

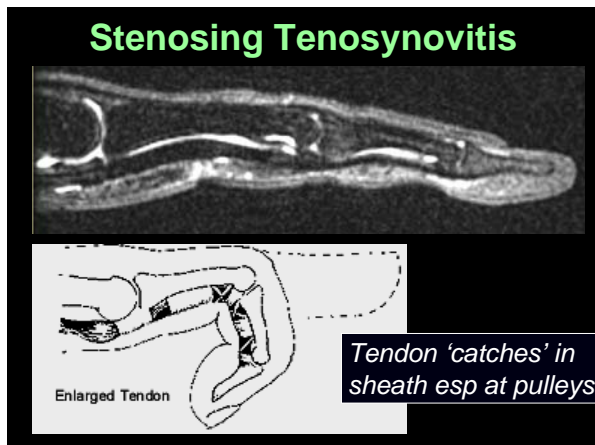

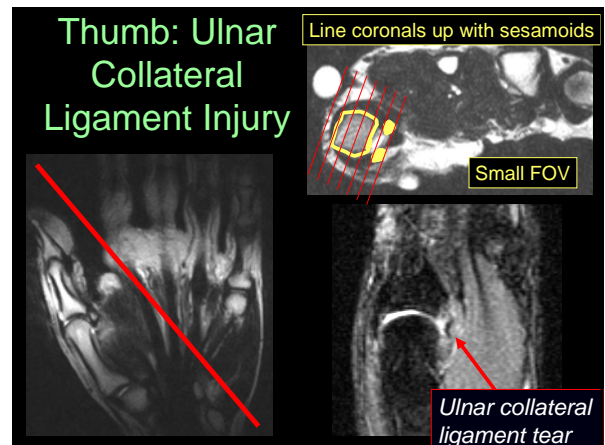

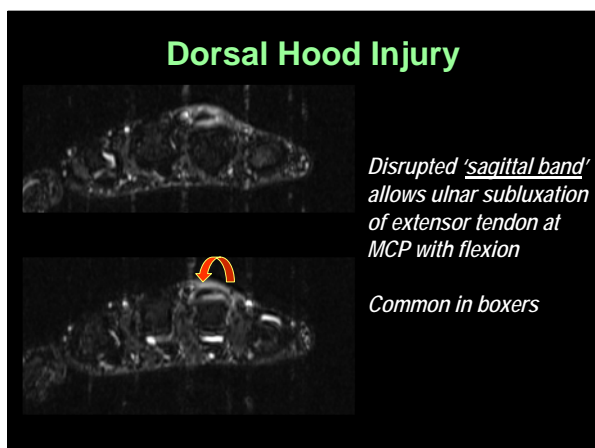

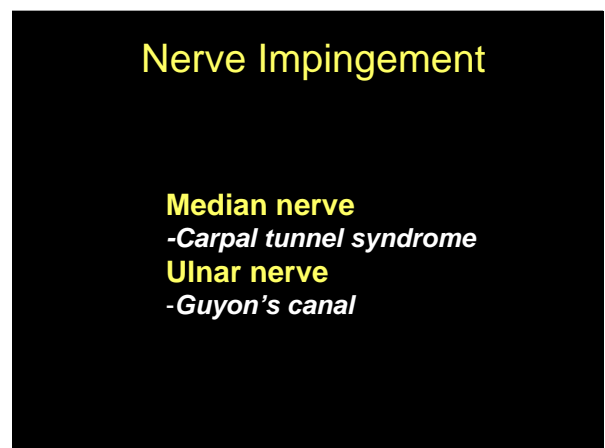

Carpal Tunnel

- Pisiform / hamate medially
- Carpal bones dorsal
- Flexor retinaculum volar
- Median nerve deep to retinaculum
- Flexor tendons
- Flexor carpi radialis: outside the carpal tunnel

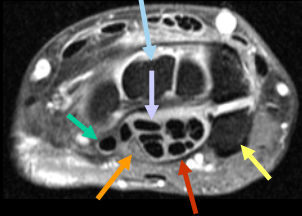

Carpal tunnel syndrome

- Flexor tenosynovitis
- Separation of tendons by synovial tissue



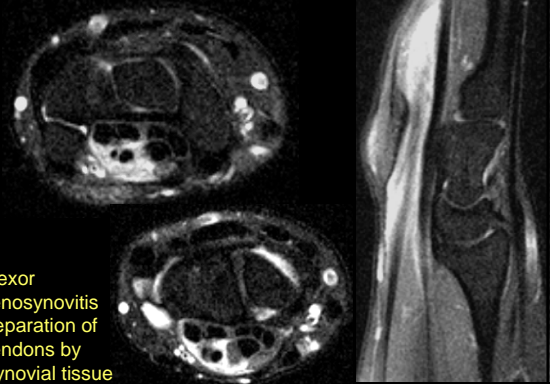

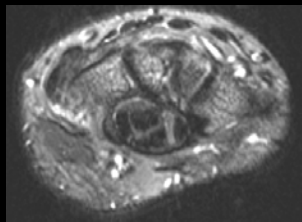

-Mass effect from muscle in carpal tunnel



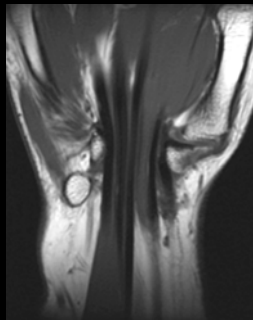

CTS: Flexor Retinaculum Bowing

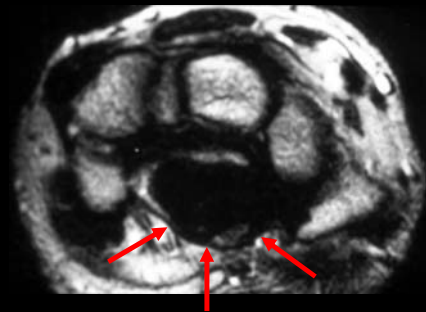

CTS: Proximal Enlargement and Fasciculation

Fasciculation:
Looks like dots inside



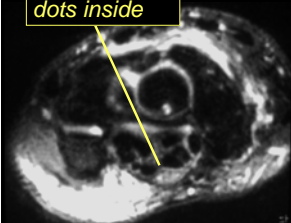

proximal



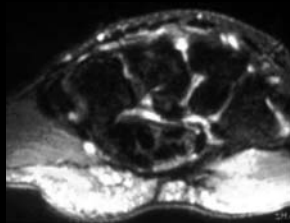

distal



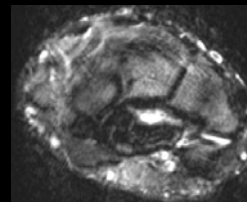

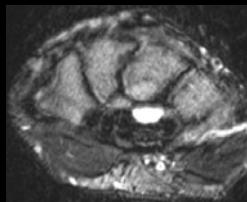

-Volar ganglion cyst in carpal tunnel



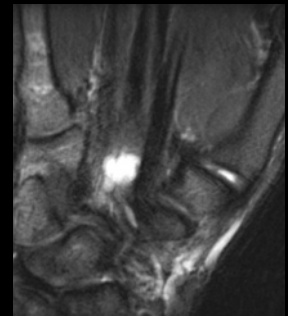

Guyon's Canal



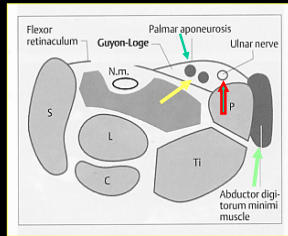

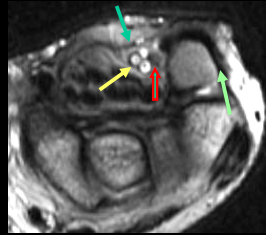

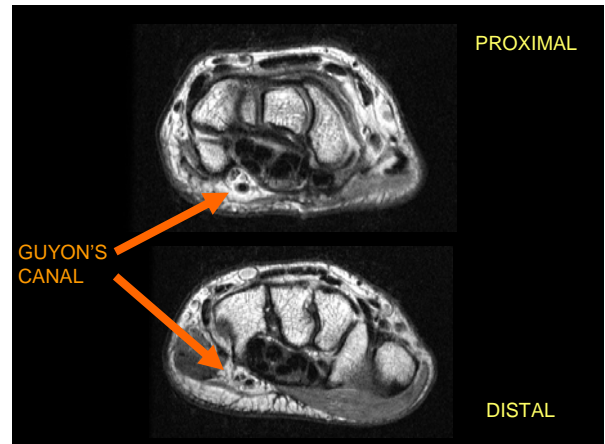

*-Ganglion cyst with
Ulnar nerve impingement*



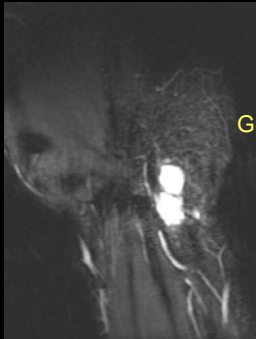

Guyon's canal



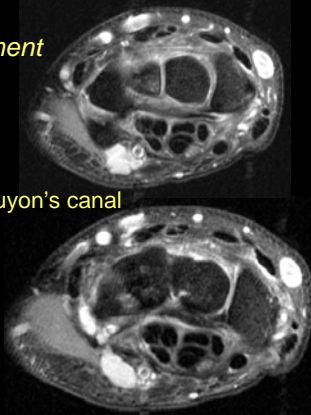

Infection

-Septic arthritis

Joint effusion
Synovial thickening / enhancement
Subchondral edema

-Osteomyelitis

Marrow edema / enhancement

*-Septic arthritis
and osteomyelitis*



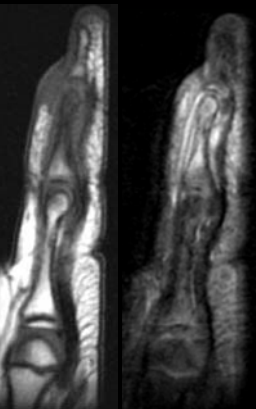

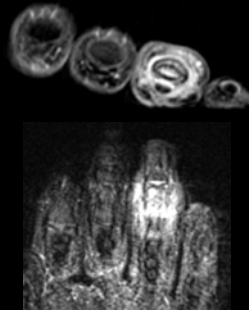

Septic arthritis and osteomyelitis



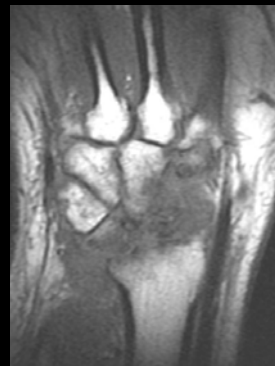

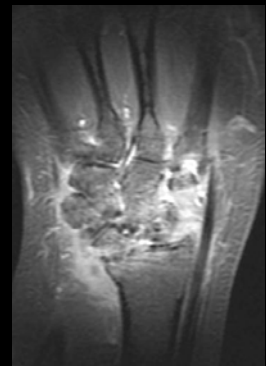

Routine MRI wrist:

- Tendon pathology
- Carpal tunnel syndrome
- Ganglion cyst
- Acute trauma
- Osteoarthritis
- AVN

MRI wrist with IV contrast:

- Mass
- Infection
- Inflammatory arthropathy

MR arthrogram:

- Ligament tear

MRI Protocol

THANK YOU