

## **MR Imaging of the Hip**

**Doris E. Wenger, M.D.**  
**Mayo Clinic, Rochester, MN**

### **Introduction**

#### **Indication for MR imaging of the hip**

- AVN
- Occult Fractures
- Labral Tear
- Tumors
  - benign and malignant
  - detect and characterize
- Soft tissue injury
  - tendon tear, muscle strain, hematoma
- Arthritis
- Hip pain with negative conventional radiograph

#### **Advantages of MRI**

- Superior soft tissue contrast
- Multiplanar Imaging
- No iodinated contrast
- No exposure to radiation
- Sensitive, accurate & cost effective
- Provides comprehensive exam

#### **Normal Anatomy of Hip Joint**

- Synovial lined ball-and-socket joint
  - Femoral head constrained within relatively deep acetabulum
  - Designed to maintain stability while transmitting large forces
  - Peri-articular soft tissue structures contribute to stability
    - capsule, ligaments, labrum, muscles & tendons
- Articular Cartilage
  - horseshoe-shaped cartilage lines acetabulum
  - cartilage-devoid region of acetabulum medially → fossa
  - acetabular fossa covered by fibrofatty tissue, synovium and ligamentum teres
  - cartilage is thin (~3mm in thickness)
  - femoral head covered with cartilage (except @ fovea)
- Acetabular Labrum
  - attached to the rim of the acetabulum
  - deepens acetabulum and provides additional coverage of femoral head
  - comprised of fibrocartilage, triangular in cross section
  - ↑ thickness posterosuperiorly & thinner anteroinferiorly
- Joint Capsule
  - extends from margin of acetabular rim to base of femoral neck
  - proximal femoral physis is intracapsular and trochanters are extra-capsular
  - inserts to acetabular rim @ base of labrum
    - creates peri-labral recess
  - extrinsic ligaments (external to fibrous capsule)
    - reinforce the joint
    - pubofemoral, iliofemoral & ischiofemoral ligaments
    - zona orbicularis encircles capsule @ base of neck

- iliofemoral ligament restricts extension and posterior displacement of hip
- ischiofemoral ligament stabilizes the hip in flexion and adduction
- pubofemoral ligament restricts hip abduction
- iliopsoas tendon & bursa
  - intimately associated with anterior aspect of hip joint
  - direct communication between joint & bursa in 10-15% of the population
  - hiatus between the iliofemoral and pubofemoral ligaments
- Ligamentum teres
  - extends from acetabular notch to fovea capitis of femoral head
  - carries artery of the ligamentum teres (supplies blood to femoral head in children)
  - may serve as transarticular route for spread of tumor

### MR Imaging Protocols

- Vary with indication and equipment
- General protocol categories
  - routine “screening” hip (R/O AVN, non-specific hip pain)
  - dedicated unilateral hip (internal derangement, lesion characterization)
  - MR arthrography (intra-articular gadolinium)
- Surface or phased array torso coil

Routine “Screening” Hip MRI Protocol		
Parameter	Sequence/Weighting	
	SE T1	FSE-XL T2
Imaging Plane	Axial	Axial
	Coronal	Coronal
TR (ms)	500-600	3000-4000
TE (ms)	minimum full	90
NEX	2	2
Matrix	256 x 256	256 x 256
FOV (cm)	38 or to fit	38 or to fit
Thickness/gap (mm)	7/3 (axial), 5/2.5 (coronal)	7/3 (axial), 5/2.5 (coronal)
Fat Saturation	no	yes

Unilateral Hip MRI Protocol		
Parameter	Sequence/Weighting	
	FSE-XL T2	FSE-XL T1
Imaging Plane	Axial	Axial
	Coronal	Coronal
	Sagittal	
TR (ms)	3500	600
TE (ms)	45	minimum full
NEX	2	2
Matrix	256 x 256 (axial) 256 x 224 (cor & sag)	256 x 256
FOV (cm)	22 (axial), 24 (cor & sag)	22 (axial), 24 (coronal)
Thickness/gap (mm)	6/2 (axial), 5/1 (cor & sag)	6/2 (axial), 5/1 (coronal)
Fat Saturation/TRF/zip512	yes	no

**MR Arthrography (2 step procedure)**

1. Intra-articular gadolinium injection
  - Fluoroscopic guidance; use sterile technique & local anesthesia
  - Access joint with 22 g spinal needle
  - Document intra-articular position with 2-3 cc's iodinated contrast
  - Inject diluted gadolinium solution
    - 10-15 cc's (titrate to patient)
    - 1:200 Gadolinium: normal saline dilution (0.1 cc Gad: 20 cc's NS)
2. MR Arthrography Imaging Protocol

<b>Post Gadolinium HIP MRI Protocol</b>			
Parameter	Sequence/Weighting		
	FSE-XL T1	FSE-XL T2	FSE-XL T1
Imaging Plane	Axial	Axial	Coronal
	Coronal or oblique coronal	Sagittal	
	Sagittal or oblique Sagittal		
TR (ms)	600-650	4000	500-600
TE (ms)	minimum full	40-45	minimum full
NEX	2	2	2
Matrix	256 x 224	256 x 256	256 x 224
FOV (cm)	16	16	16
Thickness/gap (mm)	3/0.5	3/0.5	3/0.5
Fat Saturation/TFF/zip512	yes	yes	no

**HIP PATHOLOGY****Labral Tears**

- ↑'d attention in orthopedic & radiology literature over past decade
- Increasingly recognized as a cause of hip pain
- Patients present with inguinal pain, painful clicking, transient locking or giving way
- Pain with flexion, adduction & internal rotation
- Common etiologies
  - OA, DDH, Perthes, Trauma
- Less common etiologies
  - Subtle structural abnormalities
  - Femoroacetabular impingement

**Femoroacetabular Impingement**

- Pathogenic factor in development of “idiopathic” osteoarthritis of the hip
- Clinical characteristics
  - painful internal rotation of hip
  - positive impingement test (pain @ 90° flexion, adduction and internal rotation)
- Etiology
  - reduced concavity of anterior femoral head-neck junction or prominent acetabular rim
  - abnormal contact between neck & anterosuperior acetabular rim
  - associated with labral tears & cartilage defects
- Two major types
  - CAM & Pincer

- Conventional radiographic findings
  - decrease in femoral head-neck offset
  - retroversion of the acetabulum
  - osteophytic or cystic changes in region of anterosuperior femoral neck
  - cystic change & sclerosis in the roof of the acetabulum
- MR imaging findings
  - labral tear (usually anterosuperior)
  - chondromalacia
  - subchondral degenerative change & edema
    - femoral head-neck junction
    - roof of acetabulum
- Treatment options
  - periacetabular osteotomy
  - femoral head-neck re-contouring procedure
  - proximal femoral osteotomy
- Diagnosis
  - combination of radiograph & MRI
  - Many structural abnormalities can be identified on conventional radiographs
  - familiarity with structural abnormalities on radiography is critical
    - early detection
    - accurate diagnosis
    - optimize treatment plan & prognosis
    - prevent or delay pain & disability

### **Normal Acetabular Labrum**

- Homogeneous low signal intensity
- Triangular morphology
- Continuous attachment between labrum and acetabulum
- Peri-labral recess between labrum and joint capsule

### **Abnormal Acetabular Labrum**

- Labral degeneration
  - abnormal signal intensity within substance of labrum
- Labral tear
  - round, blunted or flattened morphology
  - intra-substance contrast material or abnormal signal extending to labral margin
  - most commonly occur in anterosuperior quadrant of the labrum
- Labral detachment
  - displaced or non-displaced
  - abnormal signal or contrast insinuation between labrum and acetabulum
- Labral thickening
  - loss of normal recess between labrum and joint capsule

### **Injuries Associated with Labral Tear or Detachment**

- Chondral defects
  - occur in up to 30% of patients with labral lesion
- Para-labral Cyst
  - may be seen with labral tear, especially with labral detachment
  - ↑ prevalence in OA, DDH & post-traumatic injury

- juxta-articular, usually superolateral or anterosuperior
- may or may not fill with gadolinium @ time of MR arthrography
- identification of cyst → should raise clinical suspicion of underlying labral tear

#### Staging of Acetabular Labral Lesions (see Figure 1)

- Stage 0
  - homogenous low signal intensity with triangular morphology
  - normal acetabular – labral interface and peri-labral recess
- Stage 1 A
  - presence of intra-labral signal which does not extend to labral margin
- Stage 2 A
  - presence of intra-substance contrast material extending to labral margin
- Stage 3 A
  - displaced or non-displaced labral detachment from acetabulum
- Stages 1 through 3, Type B
  - described in Type A 1-3 with addition of hypertrophy of labrum
  - obliteration of peri-labral recess

– as



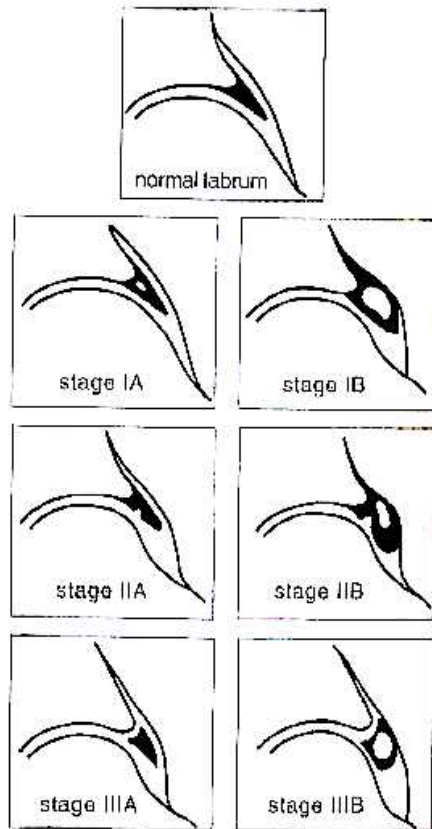

**Figure One:** Schematic diagram illustrating the classification system used to stage labral abnormalities (Czerny et al, Radiology 1996; 200:225-230)

### **Accuracy of MRI for Diagnosis of Acetabular Labral Tear**

- MR arthrography
  - 90 % sensitivity
  - 91 % accuracy
- Conventional MR imaging
  - 30 % sensitivity
  - 36 % accuracy

### **Advantages of MR Arthrography**

- Accurate anatomic delineation of labral anatomy and pathology
- Increased sensitivity for detection of labral pathology
  - contrast dissects into labrum or between labrum and acetabulum
  - ↑ conspicuity labral tear and/or detachment
- Comprehensive evaluation of bones & soft tissues within and about the joint

### **Osteonecrosis**

- Femoral head is the most common site
- Pathogenesis → vascular compromise
  - intra-osseous hypertension with vascular stasis
  - thromboembolic abnormalities
  - traumatic disruption of blood vessels
- Risk Factors
  - corticosteroids
  - alcoholism
  - pancreatitis
  - hemoglobinopathies (sickle cell disease)
  - collagen vascular disease
  - trauma
  - barotrauma

### **MR Imaging of AVN**

- Sensitivity, specificity & accuracy of MRI for diagnosis of AVN is > in 90%
- MRI is more sensitive than CT or nuclear scintigraphy
- MRI is 97% sensitive and 98% specific in differentiating AVN from other pathology
- MRI also effective for evaluating for associated joint effusion & marrow edema
  - edema may extend to intertrochanteric region (especially with Stage III)
  - joint effusions are variable in size (larger in Stage III and IV)
- Imaging features vary with stage and extent of disease
- Focal subchondral signal abnormality on T1 and T2 weighted images
  - crescentic, round, band-like focus of abnormal subchondral signal
  - may be demarcated by a serpiginous margin
- “Double Line Sign”
  - pathognomonic for AVN
  - concentric bands of low & high SI on T2 weighted images
  - reactive granulation tissue at interface between necrotic & normal bone

## **Transient Bone Marrow Edema**

- Also known as transient osteoporosis
- Self-limited disorder, gradual onset of pain over weeks to months
- May be regional and migratory
- Gradual onset of pain over weeks to months
- Typical affects patients in the 20-50 year age range
- Male to female ratio 3:1
- Hip is the most common joint involved

## **Imaging features of Transient Bone Marrow Edema**

- Radiographs shows regional osteopenia of femoral head and neck
- No erosions or joint space narrowing
- MRI is the imaging modality of choice
  - highly sensitive and specific
- MR imaging findings
  - ill-defined region of signal abnormality with low T1 & high T2 signal
  - involves femoral head & neck from joint surface to intertrochanteric region
  - absence of focal subchondral defect to indicate etiology due to AVN or fracture
  - signal abnormality resolves over 3-6 months if followed with sequential MRI

## **Fractures**

- MRI sensitive & specific for occult fracture detection
  - stress fractures
  - non-displaced traumatic fractures (e.g. femoral neck)
- Accurate diagnosis can be difficult on radiographs
  - especially elderly osteoporotic patients
- Early and accurate diagnosis is critical for prompt and appropriate treatment
- MRI is imaging modality of choice
  - patients with high clinical suspicion of fracture & negative radiograph
- Spectrum of fractures detected on MRI with negative x-ray
  - femoral neck fractures
  - intertrochanteric fractures
  - stress fractures
  - subchondral insufficiency fracture of the femoral head
  - extra-articular sites
    - pubic rami
    - sacrum
    - supra-acetabular ilium
- **Stress Fractures**
  - fatigue
    - abnormal stress applied to normal bone
  - insufficiency
    - normal stress applied to abnormally weakened bone
- Etiology of insufficiency fractures
  - osteoporosis
  - RA
  - osteomalacia
  - renal osteodystrophy
  - radiation
- MR imaging of insufficiency type stress fractures
  - comparable sensitivity & superior specificity to nuclear scintigraphy
  - T1 weighted images
    - linear focus of low SI
    - surrounded by larger ill-defined region of hazy or reticulated ↓ in SI

- T2 weighted images
  - linear focus of low SI
  - surrounded by larger region of high SI
  - signal abnormality >>'r than on T1
  - ↑ sensitivity for detection with fat suppression techniques
- frequently associated with soft tissue edema
- **Subchondral insufficiency fracture of femoral head**
  - typically seen in osteoporotic women
  - acute onset of pain
  - no risk factors for AVN
  - MR imaging
    - bone marrow edema which may extend to intertrochanteric region
    - transverse linear focus of low SI in subchondral region of femoral head
  - may progress to subchondral collapse

### **Arthropathies**

- Differential diagnosis for arthritides of the hip joint
  - osteoarthritis
  - inflammatory arthritis
  - septic arthritis
  - other (PVNS, synovial chondromatosis)
- MRI is not usually required for diagnosis. Correlation with radiographs is critical.

### **Septic Arthritis**

- More common in children than adults
- Risk factors
  - septicemia
  - previous joint injection
  - immunocompromised status
- Radiographs
  - may be negative
  - osteopenia
  - periarticular soft tissue swelling
  - ± erosions & joint space narrowing
- MR imaging features
  - joint effusion & synovitis
  - ± erosions & joint space narrowing
  - late stage may reveal extra-articular extension
    - periarticular soft tissue edema
    - soft tissue abscess
    - osteomyelitis

### **Pigmented Villonodular Synovitis**

- Benign proliferative synovial process
- Involves joint, bursa or tendon sheath
- Typically affects young to middle-age adults
- Anatomic sites of predilection
  - knee (80%), hip, ankle, shoulder
- Conventional Radiography
  - hyperdense joint effusion
  - preservation of joint space & bone density, ± bone erosions
- MR Imaging Features
  - joint effusion with nodular synovial thickening
  - nodular masses with low SI on T1 & T2 weighted images



- due to hemosiderin deposition
- low SI nodules typically surrounded by high SI fluid on T2 weighted images
- ± blooming on gradient echo image acquisition
- differential diagnosis
  - synovial chondromatosis
  - chronic proliferative synovitis
  - hemophilic arthropathy

### **Synovial Chondromatosis**

- Cartilage metaplasia in synovium
- Monoarticular disease, M:FM ratio 2:1, peak incidence 3<sup>rd</sup>-5<sup>th</sup> decade
- Skeletal distribution
  - knee (50%), hip, elbow, shoulder, ankle
- Conventional radiography
  - multiple, calcified intra-articular loose bodies of fairly uniform size
  - 70-75% show calcification on x-ray
  - preservation of joint space & normal bone density
- MR Imaging features
  - joint effusion (high SI on T2 weighted images)
  - multiple tiny round low signal intensity nodules of uniform size
  - low SI on T1 & T2
    - low T2 signal reflects calcification/mineralization
  - ± bone erosions
  - differential diagnosis on x-ray
    - osteoarthritis
    - trauma
    - osteochondritis dissecans
    - neuropathic joint disease
  - differential diagnosis on MRI
    - PVNS
    - rheumatoid arthritis
    - chronic proliferative synovitis

### **Miscellaneous Pathology-Diagnostic dilemmas & tumor simulators**

- Occult neoplasms (e.g. lymphoma)
- Osteoid osteoma
- Calcific tendonitis
- Myositis ossificans

### **Bibliography**

1. Abe I, Yoshitada H, Oinuma K, et al. Acetabular Labrum: abnormal findings at MR Imaging in asymptomatic hips. *Radiol* 2000;216:576-581.
2. Andrews CL. From the RSNA refresher courses: Evaluation of the marrow space in the adult hip. *RadioGraphics* 2000;20:S27-S42.
3. Beck M, Kalhor M, Leunig M, Ganz R. Hip morphology influences the pattern of damage to the acetabular cartilage. *The Journal of Bone and Joint Surgery* 2005;87-B:1012-18.
4. Beltran J, Herman LJ, Burk JM, et al. Femoral head avascular necrosis: MR imaging with clinical-pathologic and radionuclide correlation. *Radiology* 1988;166:215-220.
5. Bluemke DA, Petri M, Zerhouni EA. Femoral head perfusion and composition: MRI and MRS evaluation in patients at risk for avascular necrosis. *Radiology* 1995;197:433-438.
6. Bogost GA, Lizerbram EK, Cruess JV. MR imaging in evaluation of suspected hip fracture: frequency of unsuspected bone and soft tissue injury. *Radiology* 1995; 197: 263-267.
7. Cotton A, Boutry N, Demondion X, et al. Acetabular Labrum: MRI in asymptomatic volunteers. *J Comput Assist Tomog.* 1998;22:1-7.

8. Czerny C, Hofmann S, Neuhold A, et al. Lesions of the Acetabular Labrum: Accuracy of MR Imaging and MR Arthrography in detection and staging. *Radiol* 1996;200:225-230.
9. Czerny C, Hofmann S, Urban M, et al. MR Arthrography of the Adult Acetabular Capsular-Labral Complex: Correlation with surgery and anatomy. *AJR* 1999;173:345-349.
10. Delaunay S, Dussault RG, Kaplan PA, Alford BA: Radiographic measurements of dysplastic adult hips. *Skeletal Radiol* 1997; 26:75-81.
11. Eijer H, Leunig M, Mahomed N, Ganz R: Cross-table lateral radiographs for screening of anterior femoral head-neck offset in patients with femoro-acetabular impingement. *Hip Int* 2001; 11:37-41.
12. Gaeta M, Mazziotti S, Minutoli F, Vince S, Blandino A. Migrating transient bone marrow edema syndrome of the knee: MRI findings in a new case. *Eur Radiol*. 2002; 12:S40-S42.
13. Ganz R, Gill TJ, Gautier E, Ganz K, Krügel N, Berlemann U: Surgical dislocation of the adult hip: A technique with full access to the femoral head and acetabulum without the risk of avascular necrosis. *J Bone Joint Surg* 2001; 83B:1119-1124.
14. Ganz R, Parvizi J, Beck M, Leunig M, Nötzli H, Siebenrock K: Femoroacetabular impingement: A cause for osteoarthritis of the hip. *Clin Orthop* 2003; 417:112-120.
15. Guerra JJ, Steinberg ME. Current concepts review: distinguishing transient osteoporosis from avascular necrosis of the hip. *JBJS* 1995; 77: 616.
16. Haims A, Katz LD, Busconi B. MR Arthrography of the Hip. *Radiologic Clinics of North America* 1998; 36:691-702.
17. Hayes CW, Conway WF, Daniel WW. MR Imaging of bone marrow edema pattern: transient osteoporosis, transient bone marrow edema syndrome or osteonecrosis. *Radiographics* 1993; 13: 1001.
18. Hodler J, Yu JS, Goodwin D, et al. MR Arthrography of the Hip: Improved Imaging of the Acetabular Labrum with Histologic Correlation. *American Journal of Roentgenology* 1995;165:887-891.
19. Ito K, Minka II MA, Leunig M, Werlen S, Ganz R: Femoroacetabular impingement and the cam-effect. *J Bone Joint Surg* 2001; 83B:171-176.
20. Jager M, Wild A, Westhoff B, Krauspe R.. Femoroacetabular impingement caused by a femoral osseous head-neck bump deformity: clinical, radiological, and experimental results. *J Orthopaedic Science* 2004;9:256-263.
21. Jelinek, J Kransdorf M, Utz J, et al. Imaging of pigmented villonodular synovitis with emphasis on MR imaging. *AJR* 1989; 152:337-342
22. Kassarian A, Yoon LS, Belzile E, Connolly SA, Millis MB, Palmer WE. Triad of MR arthrographic findings in patients with cam-type femoroacetabular impingement. *Radiol* 2005;236:588-592.
23. Lafforgue P, Dahan E, Chagnaud C, Schiano A, Kasbarian M, Acquaviva PC: Early-stage avascular necrosis of the femoral head: MR imaging for prognosis in 31 cases with at least 2 years of follow-up. *Radiol* 1993;187:199-204.
24. Leunig M, Beck M, Morteza K, Young-Jo K, Werlen S, Ganz R. Fibrocystic changes at anterosuperior femoral neck: prevalence in hips with femoroacetabular impingement. *Radiol* 2005;236:237-246.
25. Leunig M, Werlen S, Ungersbock A, Ito K, Ganz R. Evaluation of the Acetabular Labrum by MR Arthrography. *J BoneJoint Surg (Br)* 1997;79-B:230-4.
26. Magee T, Hinson G. Association of Paralabral Cysts with Acetabular Disorders. *American Journal of Roentgenology* 2000;174:1381-1384.
27. May DA, Purins JL, Smith DK. MR Imaging of occult traumatic fractures and muscular injuries of the hip and pelvis in elderly patients. *AJR* 1996;166, 1075.
28. Mitchell DG, Rao VM, Dalinka MK, et al. Femoral head avascular necrosis: correlation of MR imaging, radiographic staging, radionuclide imaging, and clinical findings. *Radiology* 1987; 162:709-715.
29. Mitchell MD, Kundel HL, Steinberg ME, Kressel HY, Alavi A, Axel L. Avascular necrosis of the hip: comparison of MR, CT, and scintigraphy. *AJR* 1986; 147:67-71.
30. Narvani AA, Tsiridis E, Tai CC, Thomas P. Acetabular labrum and its tears. *Br J Sports Med* 2003; 37:207-211.
31. Oka M, Monu JUV. Prevalence and patterns of occult hip fractures and mimics revealed by MRI. *AJR* 2004; 182:283-288.
32. Parker RK, Ross GJ, Urso JA. Transient osteoporosis of the knee. *Skeletal Radiol*. 1997; 26:306-309.
33. Petersilge CA, Hasque MA, Petersilge WJ, et al. Acetabular Labral Tears: Evaluation with MR Arthrography. *Radiology* 1996;200:231-235.
34. Petersilge CA. From the RSNA Refresher Courses. Chronic Adult Hip Pain: MR Arthrography of the Hip. *RadioGraphics* 2000; 20:S43-S52.

35. Petersilge CA. MR Arthrography for Evaluation of the Acetabular Labrum. *Skeletal Radiol* 2001;30:423-430.
36. Raffi M, Mitnick H, Klug J, Firoozmia H. Insufficiency fracture of the femoral head: MR imaging in three patients. *AJR* 1997; 168:159-163.
37. Reynolds D, Lucas J, Klaue K: Retroversion of the acetabulum: A cause of hip pain. *J Bone Joint Surg* 1999; 81B:281-288.
38. Satoshi L, Yoshitada H, Shimizu K, et al. Correlation between bone marrow edema and collapse of the femoral head in steroid-induced osteonecrosis. *AJR* 2000; 174:735-743.
39. Schmid MR, Notzli HP, Zanetti M, Wyss TF, Hodler J. Cartilage lesions in the hip: diagnostic effectiveness of MR arthrography. *Radiology* 2003; 226:382-386.
40. Siebenrock KA, Schoeniger R, Ganz R: Anterior femoro-acetabular impingement due to acetabular retroversion: Treatment with periacetabular osteotomy. *J Bone Joint Surg* 2003; 85A:278-286.
41. Steinbach LS, Palmer WE, Schweitzer ME. Special Focus Session. MR Arthrography. *RadioGraphics* 2002;22:1223-1246.
42. Steinberg ME, Hayken GD, Steinberg DR. A quantitative system for staging avascular necrosis. *JBJS (Br)* 1995;77:34-41.
43. Stoller DW. Magnetic Resonance Imaging in Orthopedics and Sports Medicine. 2<sup>nd</sup> Edition. Lippincott-Raven. 1997. Chapter 6. The Hip. Pgs 93-2002.
44. Tönnis D, Heinecke A: Acetabular and femoral anteversion: Relationship with osteoarthritis of the hip. *J Bone Joint Surg* 1999; 81A:1747-1770.
45. Trousdale RT, Ekkernkamp A, Reinhold G, Wallrichs SL. Periacetabular and intertrochanteric osteotomy for the treatment of osteoarthritis in dysplastic hips. *The Journal of Bone and Joint Surgery* 1995; 77:73-85.
46. Tuckman G, Wirth CZ. Synovial osteochondromatosis of the shoulder: MR findings. *J Comput Assist Tomography* 1989; 13:360-361.
47. Vande Berg B, Malghem J, Goffin EJ, Duprez TP, Maldague BE. Transient epiphyseal lesions in renal transplant recipients: presumed insufficiency stress fractures. *Radiol* 1994; 191:403-407.
48. Vande Berg BC, Malghem JJ, Lecouvet FE, Jamart J, Baudouin EM. Idiopathic bone marrow edema lesions of the femoral head: predictive value of MR imaging findings. *Radiol* 1999;212:527-535.
49. Weatherall PT (editor). Magnetic Resonance Imaging Clinics of North America: Musculoskeletal Soft Tissue Imaging, Vol 3 (4). Philadelphia: W.B. Saunders, Co., 1995.
50. Wilson AJ, Murphy WA, Hardly DC, Totty WG. Transient osteoporosis: transient bone marrow edema? *Radiol* 1988;167:757-760.

L:\DEW\Talk 5.2006\ISMRM MR Imaging of hip 5.2006