Neuroimaging with MRI: Some of the Things We Can See

Robert W Cox, PhD

Scientific and Statistical Computing Core
DIRP / NIMH / NIH / DHHS / USA / Earth



06 Dec 2007

Preview of Coming Attractions

- Quick overview of MRI physics (all on one slide!)
- Some images and their applications
 - T1-weighted = gray/white/CSF delineation
 - T2-weighted = detection of tissue abnormalities
 - T2*-weighted = venography
 - Contrast agents
 - Enhancement of signals from various tissue types/conditions
 - DCEMRI & tumor quantification
 - Diffusion weighted imaging = white matter quantification
- Imaging brain function with MRI
- Brain atlases and statistical neuroanatomy

Synopsis of MRI

- 1) Put subject in big magnetic field [and leave him there]
⇒ Magnetizes the H nuclei in water (H_2O)
- 2) Transmit radio waves into subject [about 3 ms]
⇒ Perturbs the magnetization of the water
- 3) Turn off radio wave transmitter
- 4) Receive radio waves re-transmitted by subject's H nuclei
⇒ Manipulate re-transmission by playing with H magnetization with extra time-varying magnetic fields during this readout interval [10-100 ms]
⇒ Radio waves transmitted by H nuclei are sensitive to magnetic fields — those imposed from outside and **those generated inside the body**:
⇒ Magnetic fields generated by tissue components change the data and so will change the computed image
- 5) Store measured radio wave data vs time
⇒ Now go back to **2)** to get some more data [many times]
- 6) Process raw (“*k*-space”) radio wave data to reconstruct images

T1-Weighted Images

- Images whose design (timing of radio pulses and data readout) is to produce **contrast** between gray matter, white matter, and CSF



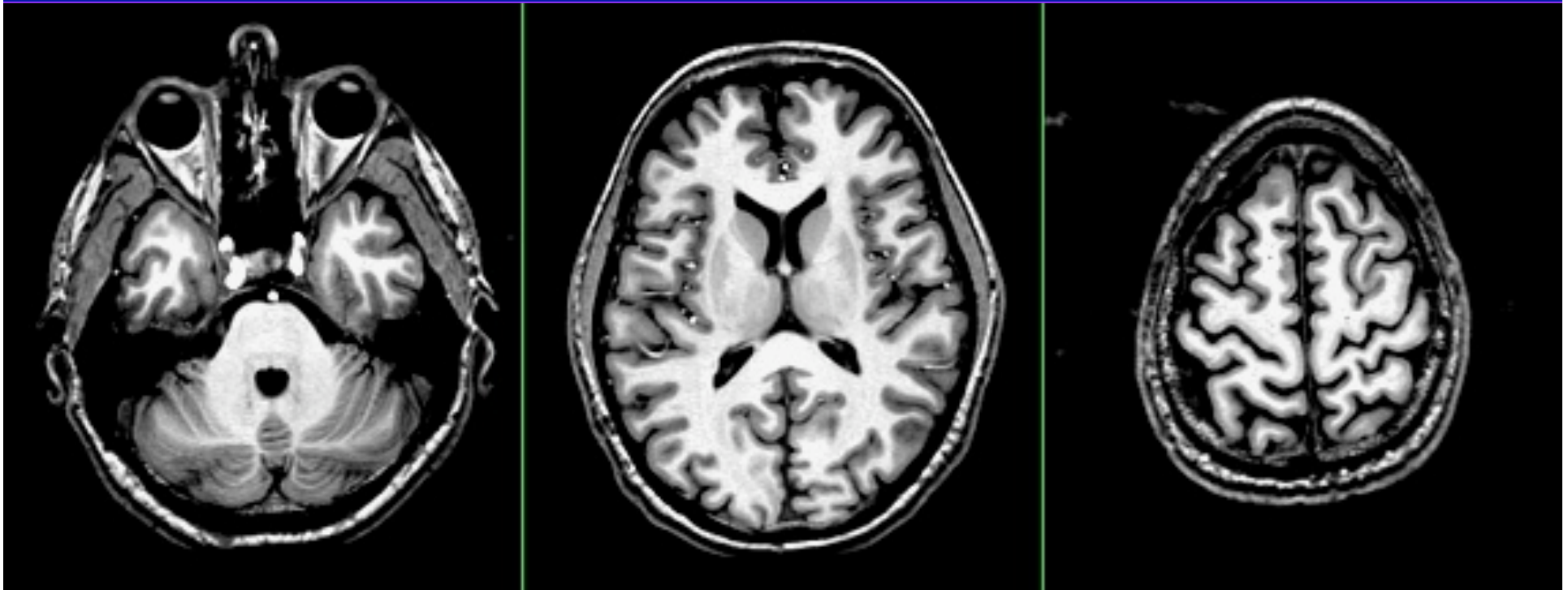

Three axial (AKA transaxial or horizontal) slices:
Spatial resolution is about 1 mm³
Acquisition time for whole head is 5-10 minutes

Zooming In



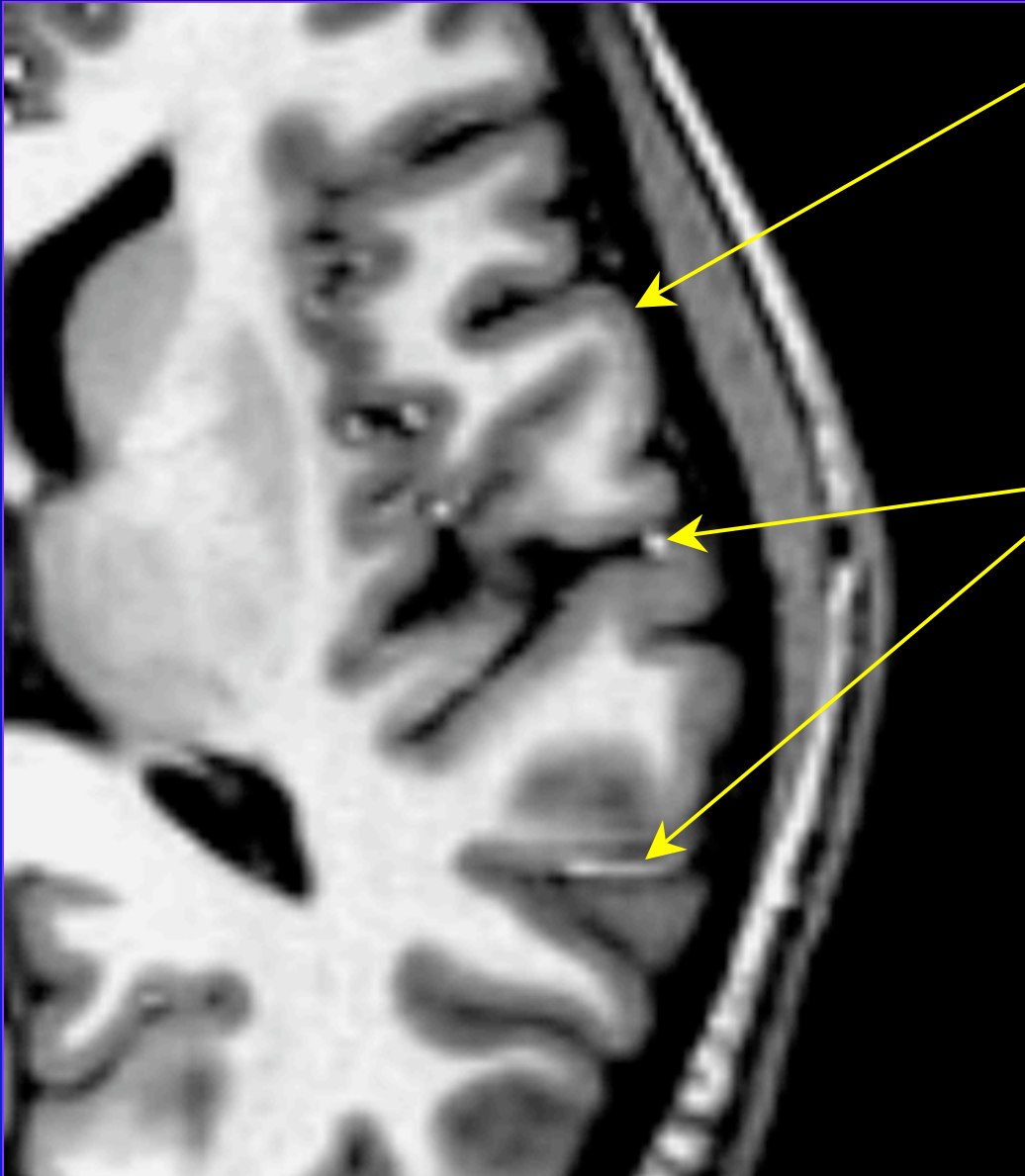

Can follow GM cortex fairly well

- Can measure thickness of cortex and try to quantify vs age and/or disease and/or genes

Bright spots and lines: arterial inflow artifact

- Leads to idea of MRA = Magnetic Resonance Angiography = acquire images to make arteries stand out even more
- Higher spatial resolution is possible
 - At the cost of scan time

Three Slices from a Volume



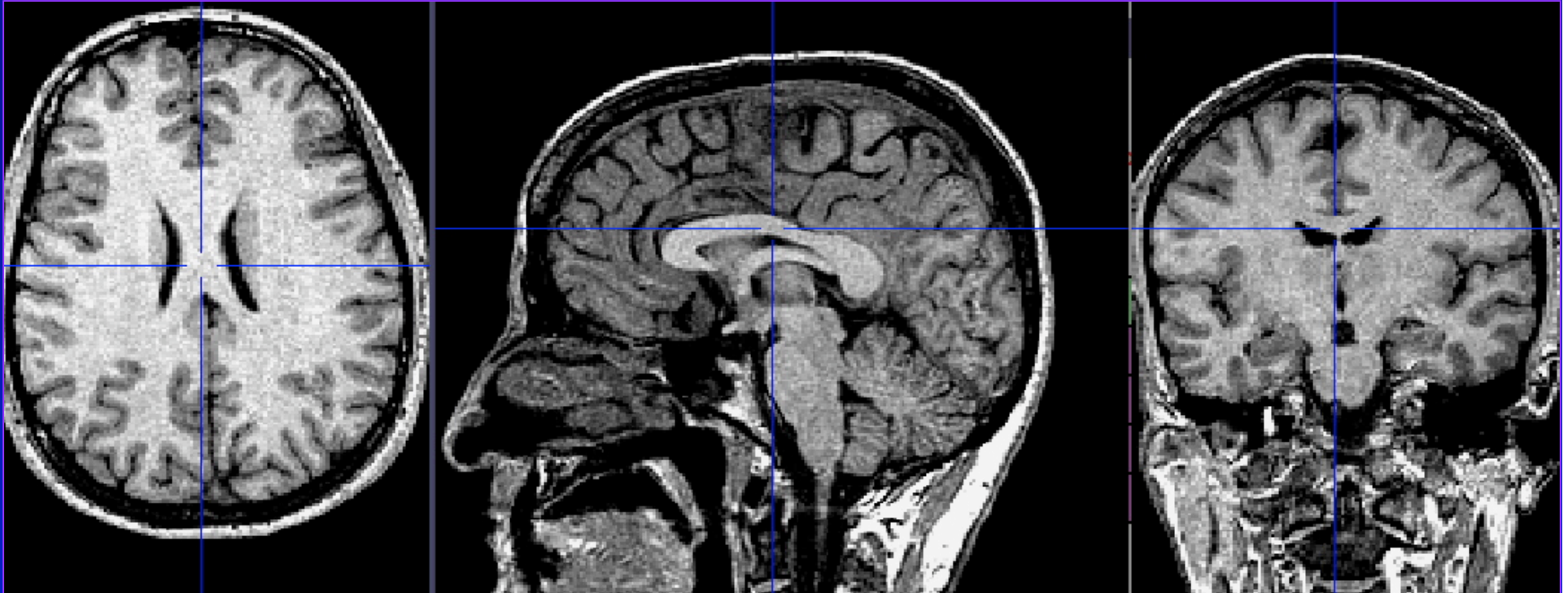

- A single acquisition is somewhat noisy
- Previous T1-weighted image was actually average of 4 separate acquisitions (to average out noise)
- MRI can be a 2D or a 3D acquisition technique

Some Bad MR Images



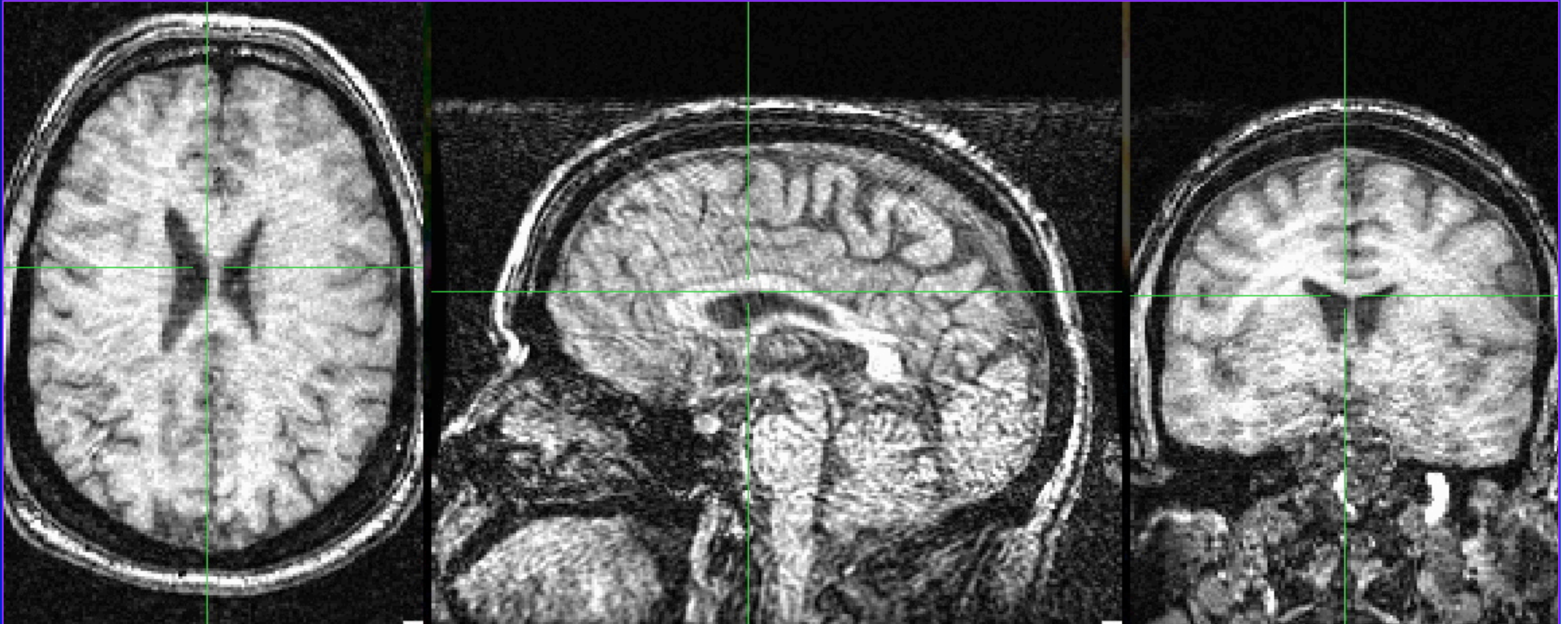

- Subject moved head during acquisition
 - Ghosting and ringing artifacts
 - Might be OK for some clinical purposes, but not much use for most quantitative brain research

MRI vs CT in the Brain

- Skull gets in the way of X-ray imaging:
 - Bone scatters X-rays much more than soft tissue
 - MRI radio waves pass unimpeded through bone



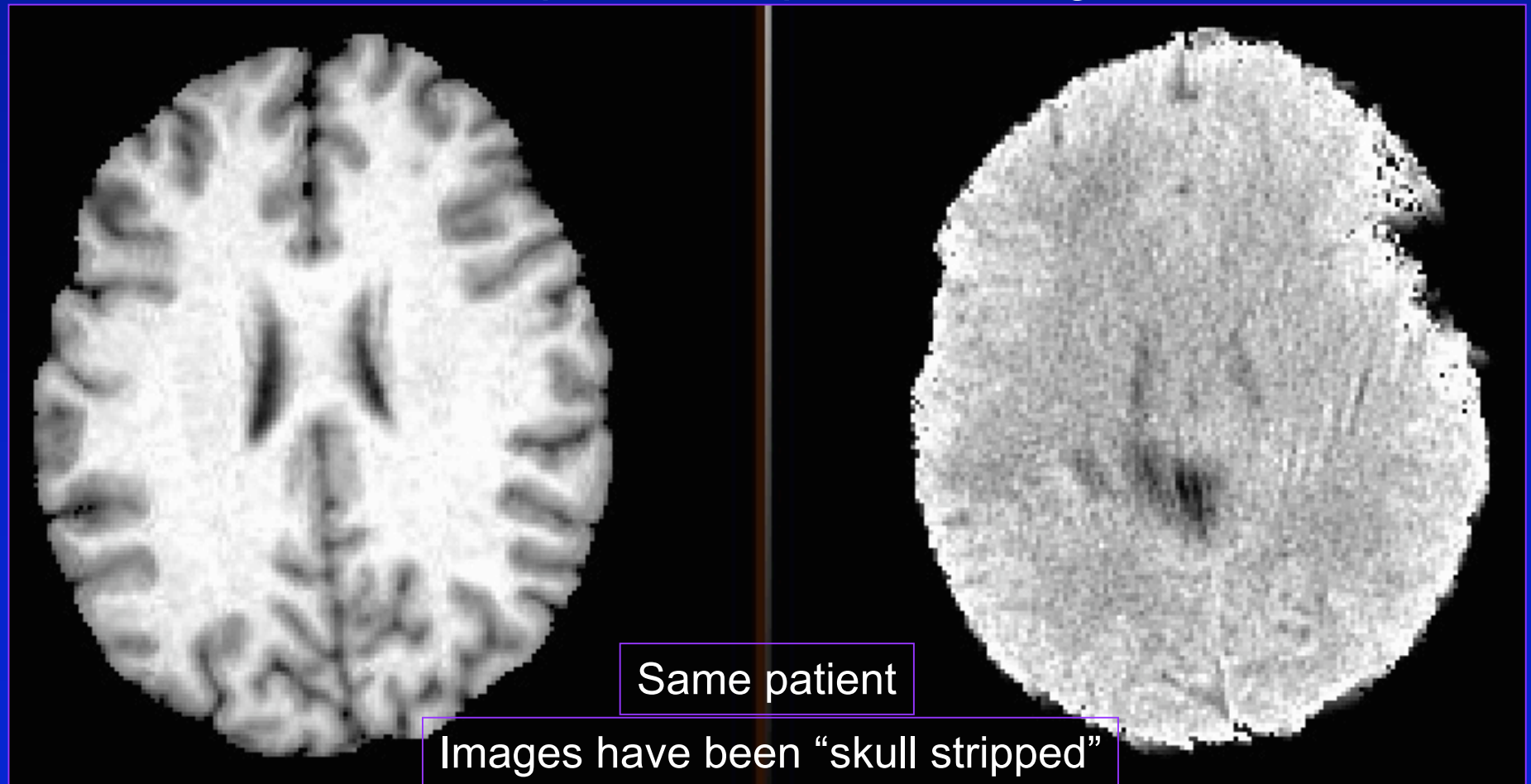

Brain Slice Animations

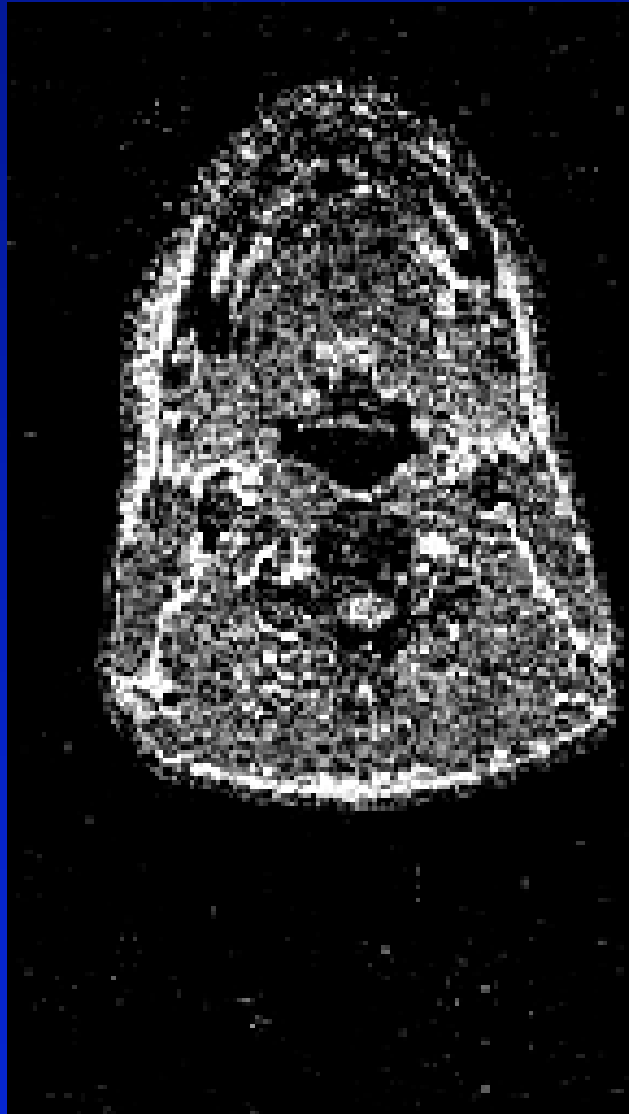

- Fun to watch (brain soup)
- More useful if movement through slices is under your direct interactive control

3D Visualization

- MR images are 3D, but screens and retinas are 2D
- Understanding 3D structures requires looking at them in different ways

Volume rendering
of T1-weighted
image showing
how corpus
callosum spreads
into hemisphere



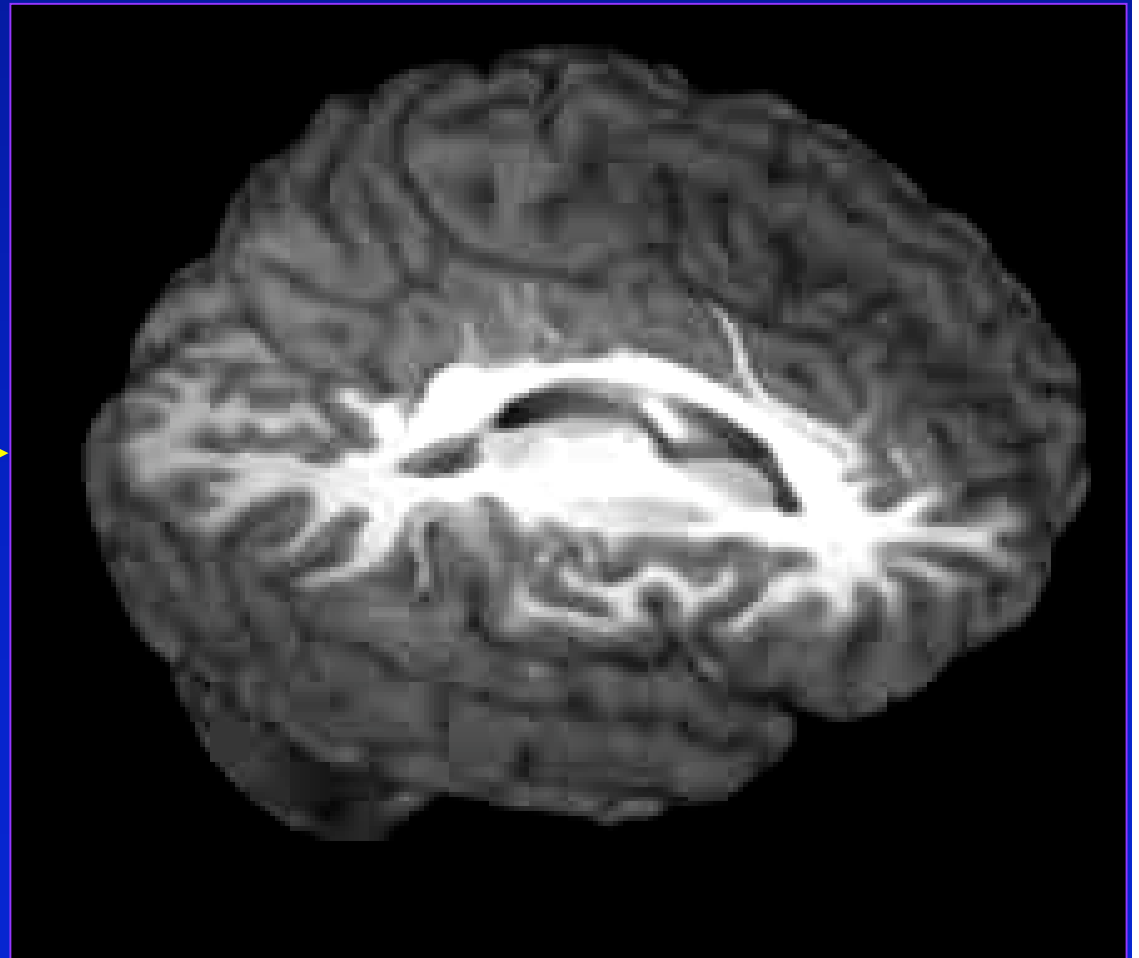

T2-Weighted Images

- Often better than T1-weighting in detecting tumors and infarcts (usually radiologists look at both types of scans)



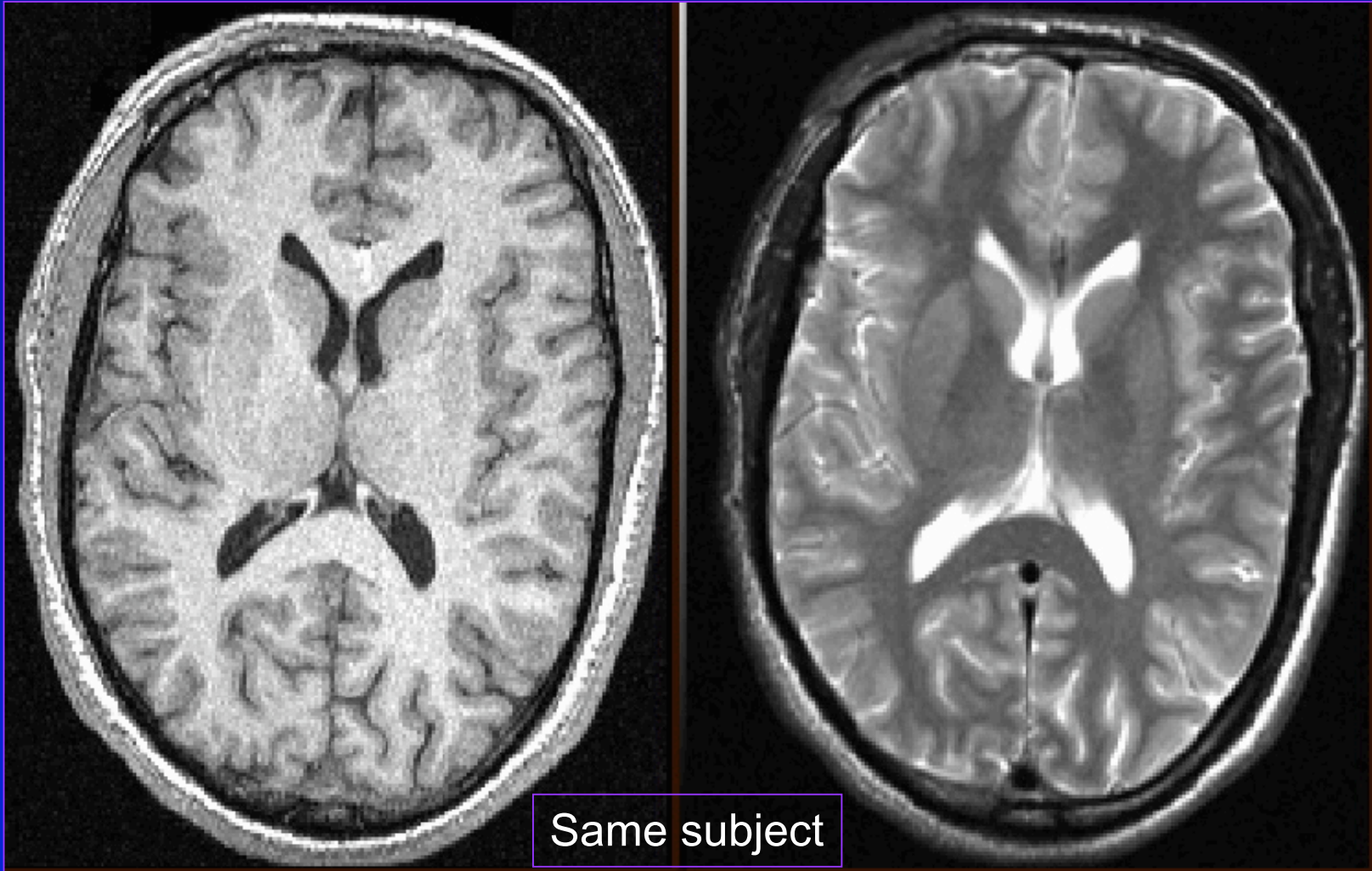

Same subject

T2*-Weighted Images

- Designed to make venous blood (with lots of deoxy-hemoglobin) darker than normal tissue = *venography*



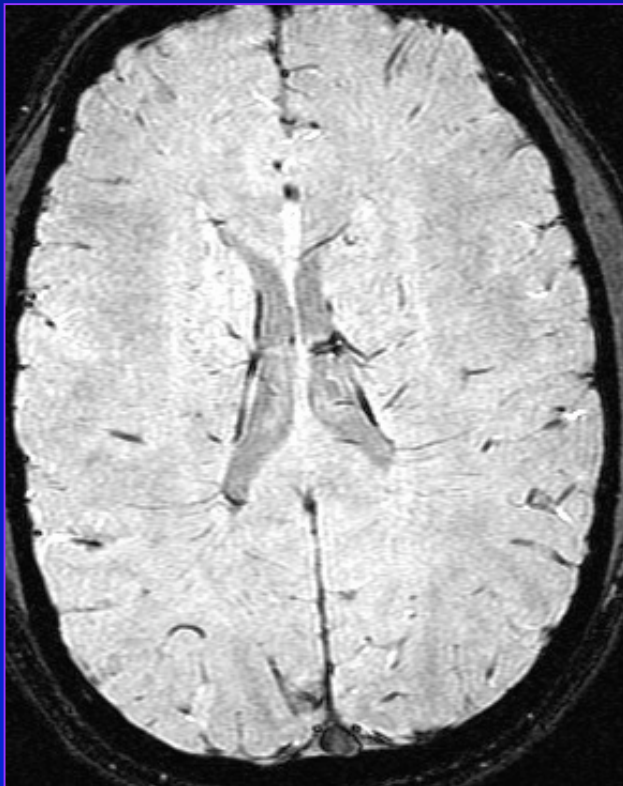

Output image



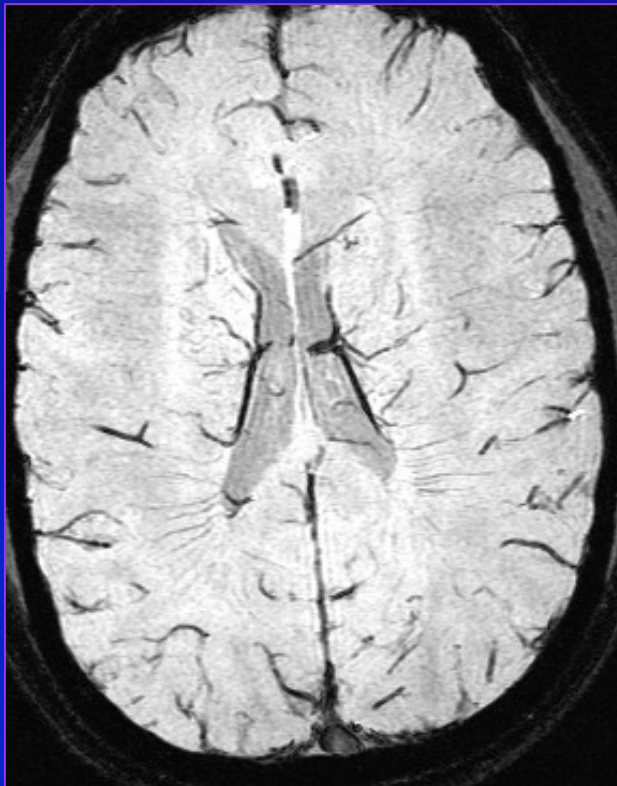

minIP ± 1 slice



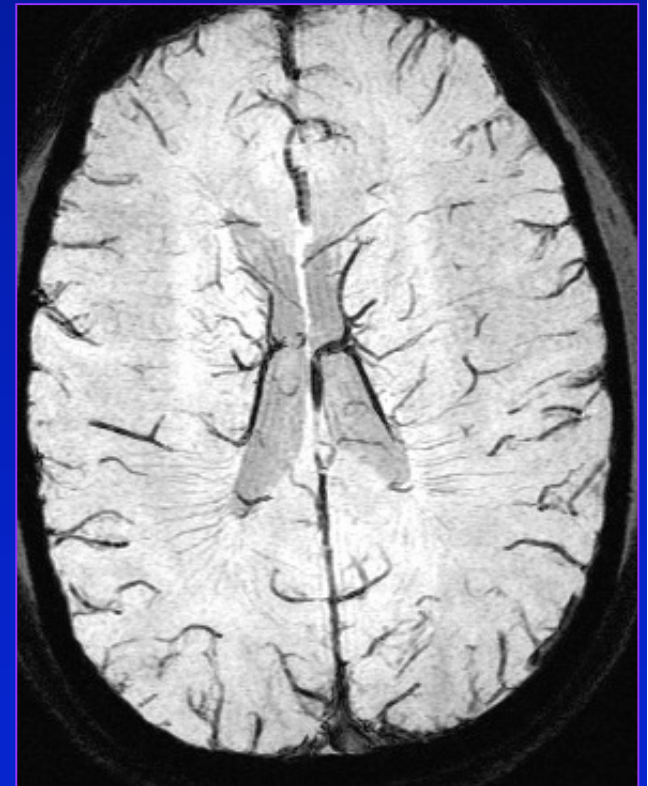

minIP ± 2 slices

Images post-processed to enhance small effects

MRI Contrast Agents

- Chemicals injected into blood, designed to alter MRI signal by affecting magnetic environment of H nuclei
 - Developed starting in late 1980s (and still continuing)
 - Used millions of times per year in USA
 - Designed to be biologically inert (only “active” magnetically)
 - About 1 person in 100,000 has allergic reaction
 - Purpose is to increase **contrast** of some tissue type
- Most commonly used is Gd-DTPA (Magnevist™)
 - Gadolinium ion (highly magnetizable) chelated to a molecule that won't pass an intact blood-brain barrier
 - Makes T1-weighted images brighter where it accumulates and makes T2- and T2*-weighted images darker
- Deoxy-hemoglobin is an **endogenous** T2* agent

Tumor: T2 and T1+contrast

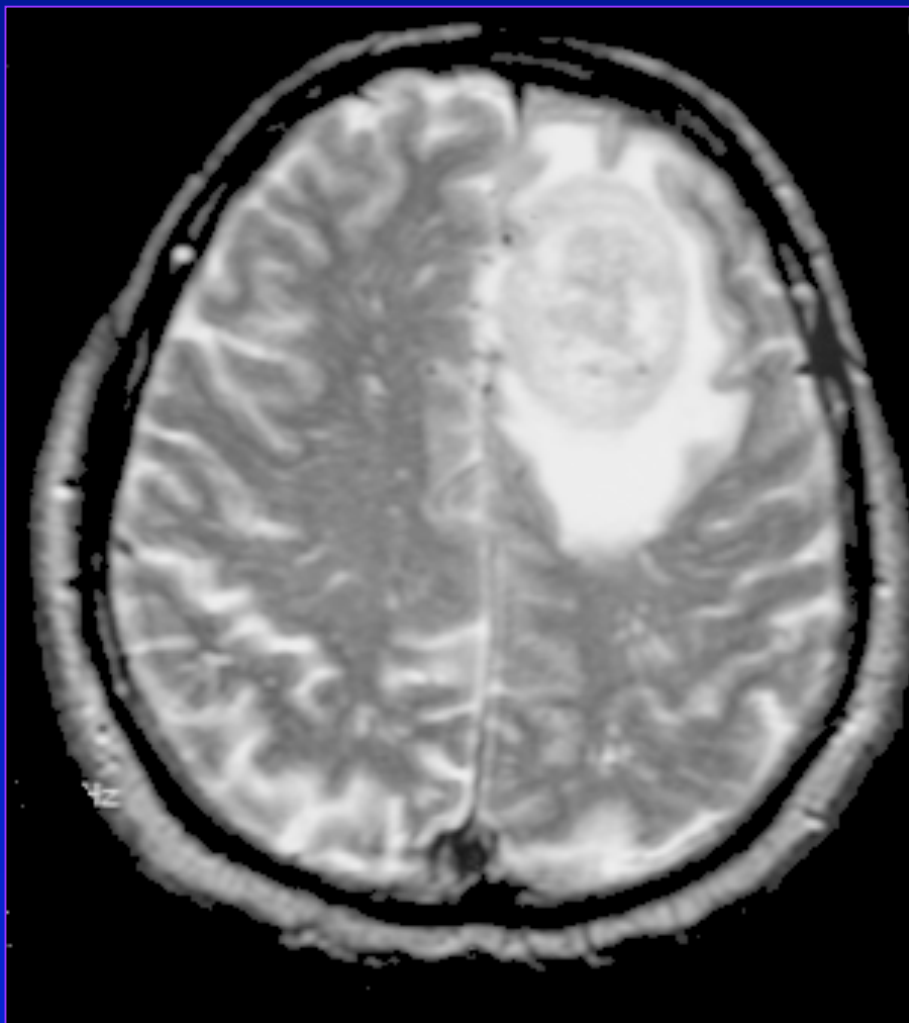

T2-weighted



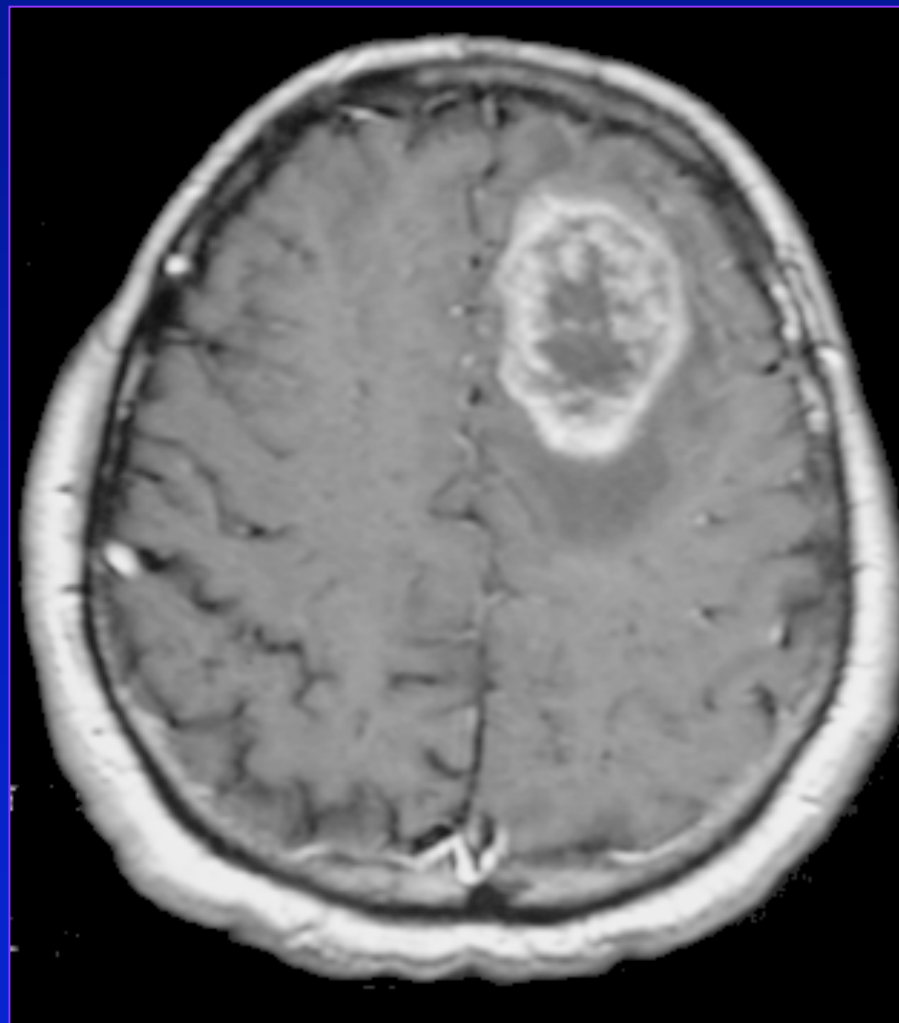

T1-weighted post-contrast

T2* MRV on a Seizure Patient



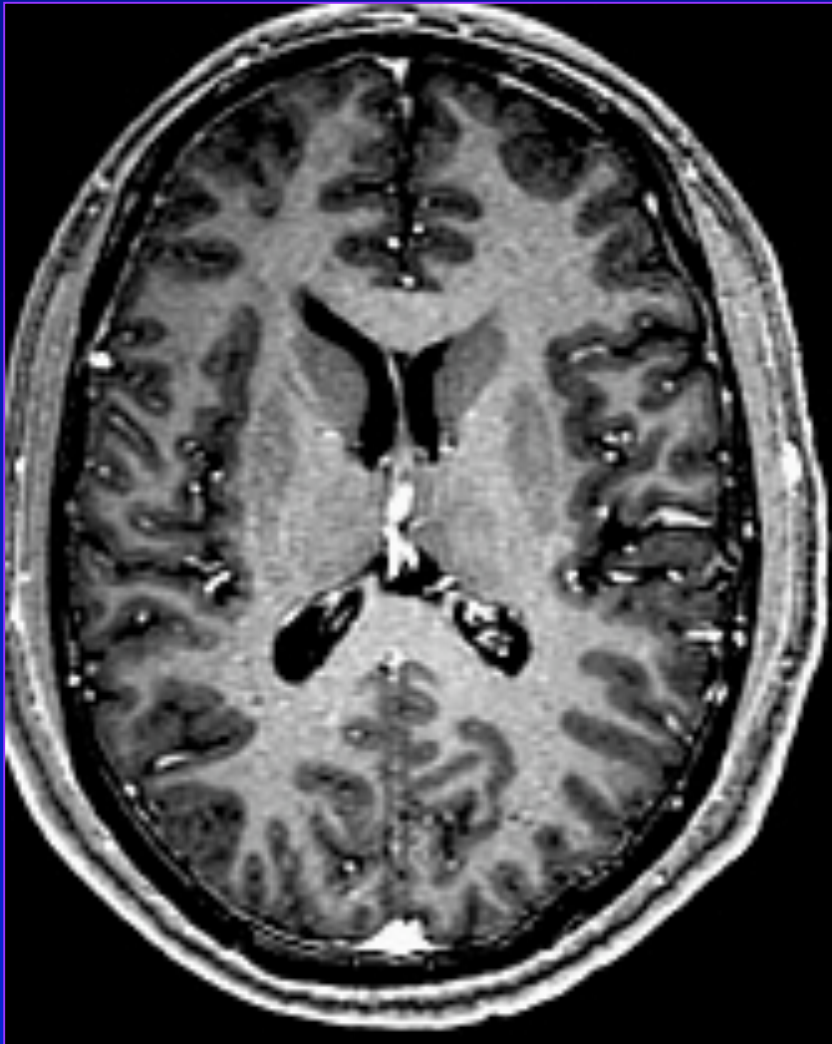

Gd-enhanced T1-weighted

Bad



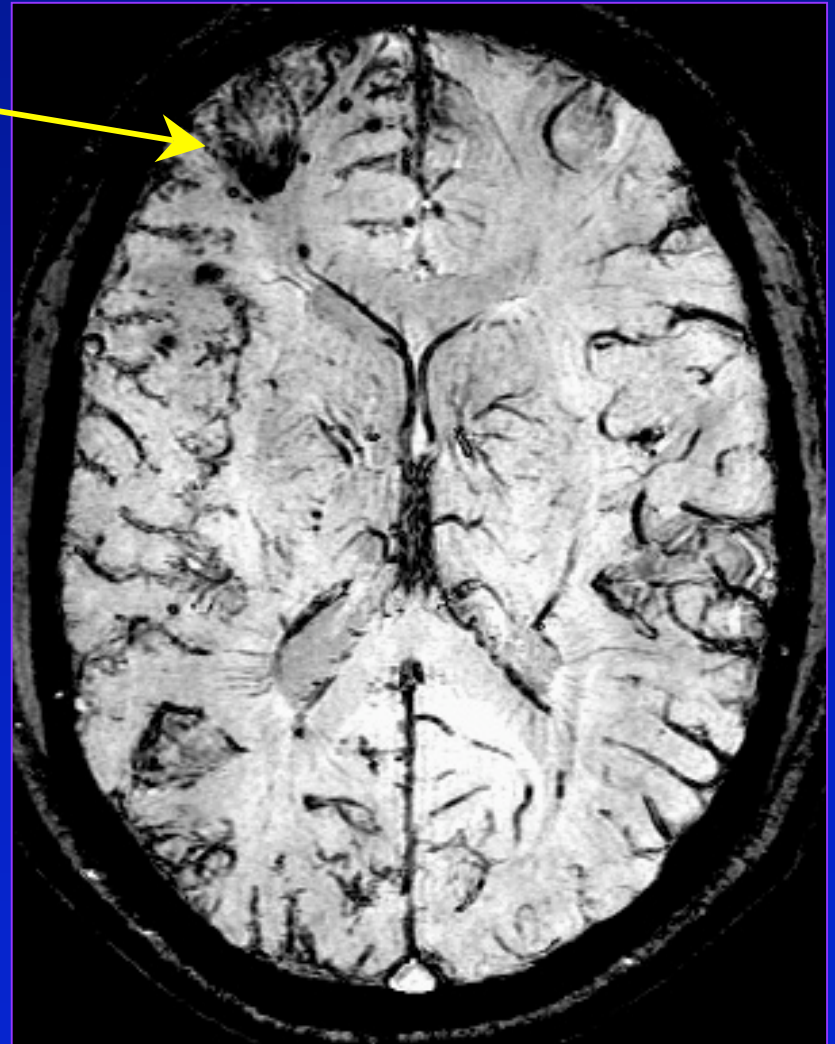

Gd-enhanced T2*-weighted

DCE-MRI and Brain Tumors

- DCE = Dynamic Contrast Enhancement
 - Inject contrast agent rapidly (“bolus”) and take rapid images of brain repeatedly to observe its influx
 - Cost of taking such rapid images: coarser spatial resolution *and* limited spatial coverage *and* more noise
 - Below: rapid T1-weighted images (**20 s per volume**)
 - 12 slices at 5 mm thickness (0.9 mm in-slice resolution)



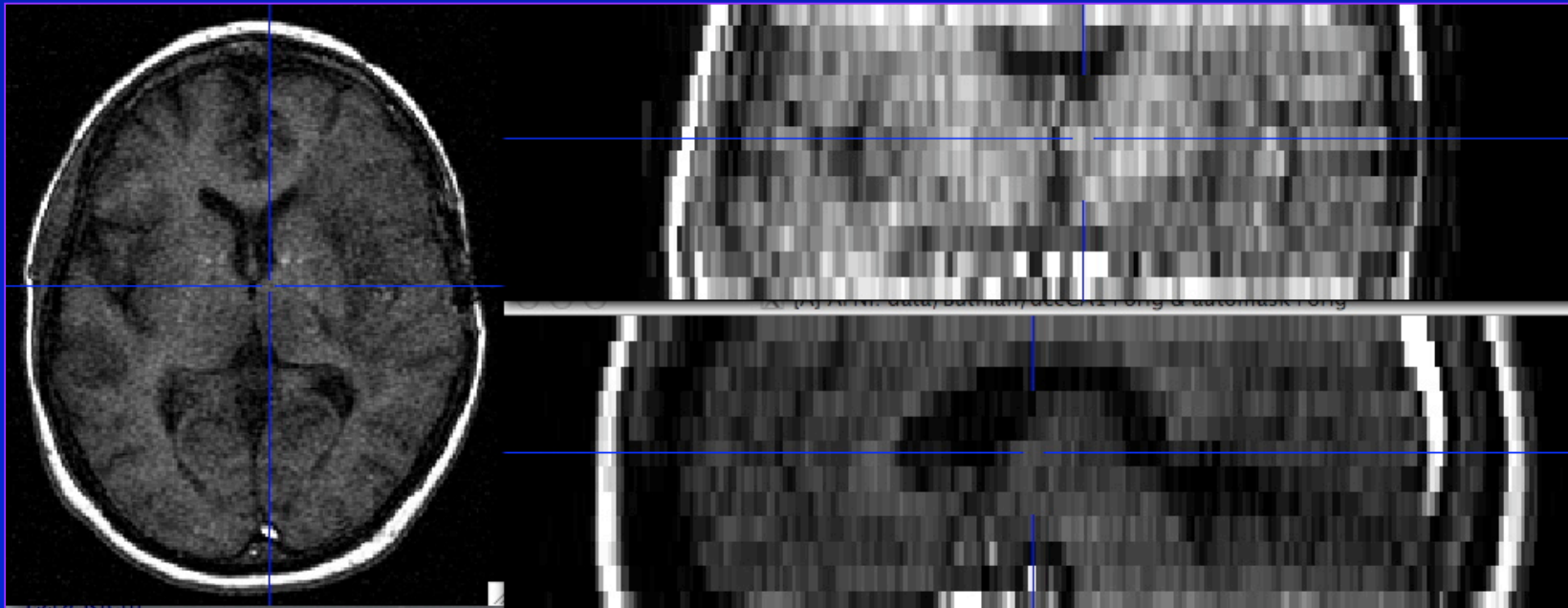

Time Series of Images



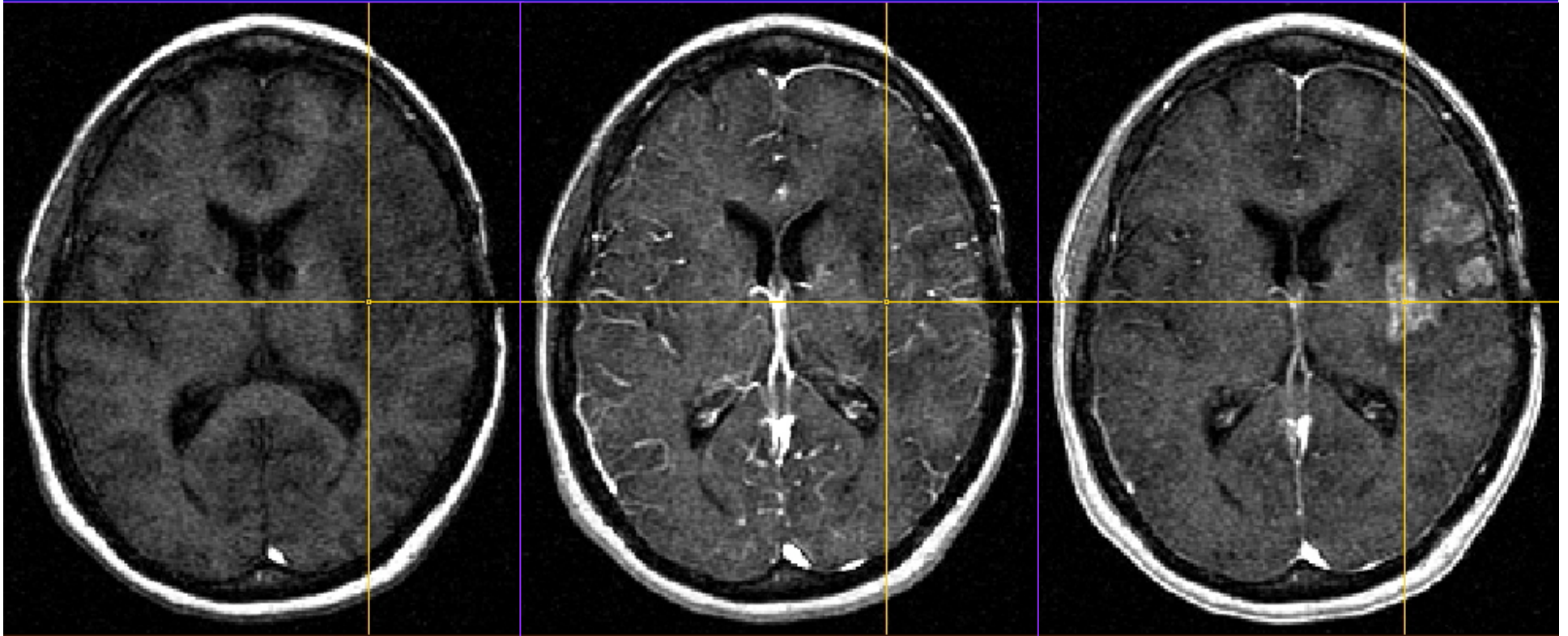

Time Point #7:
Before Gd hits
(bright spot =
sagittal sinus)

Time Point #9:
Gd into vessels

From John Butman's
group in NIH/CC

Time Point #23:
Gd leaks into tumor
(now mostly gone
from vessels)

Time Courses of Voxel Intensities



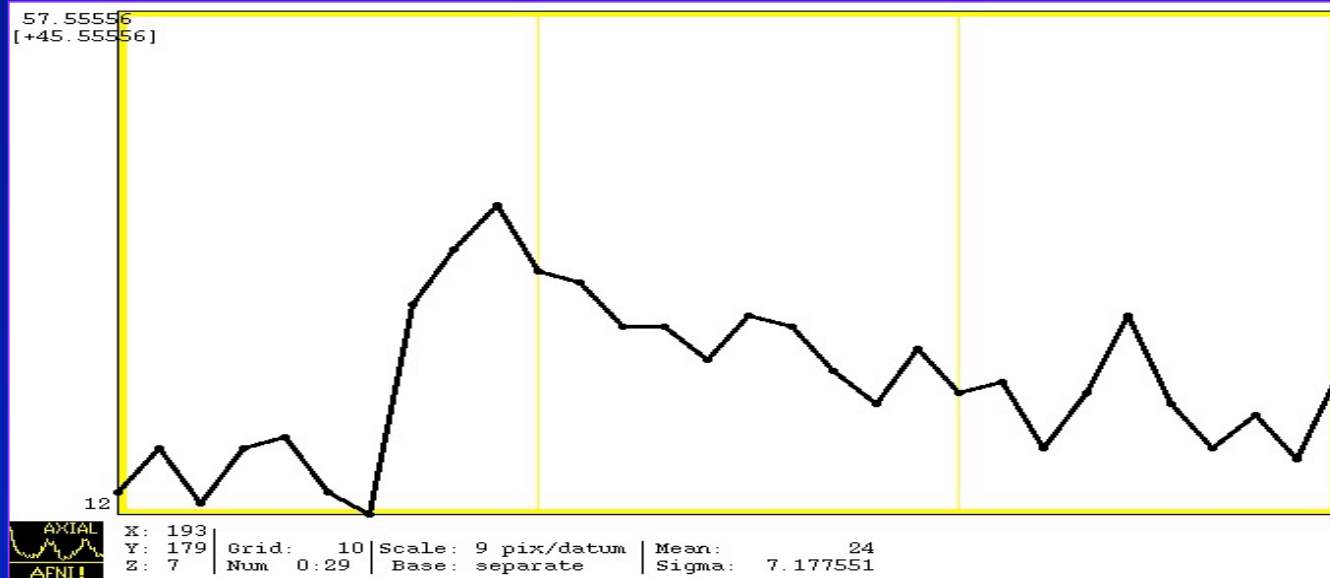

- Voxel in vessel
 - This data is used as “arterial input function” for math model below



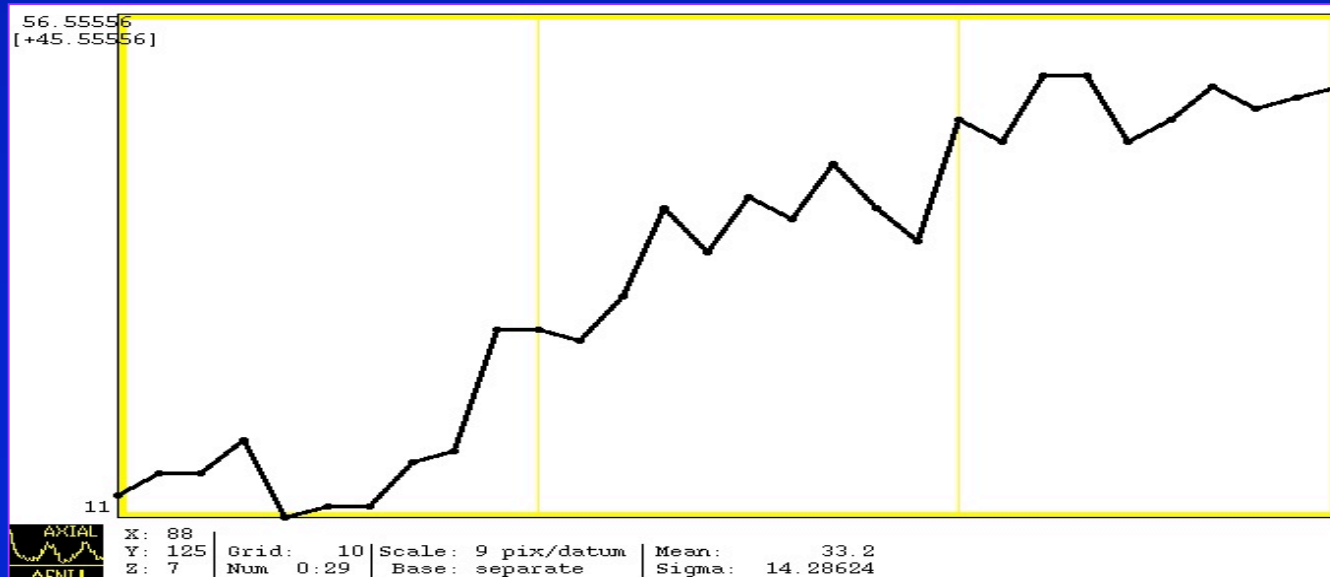

- Voxel in tumor
 - Can fit math model of Gd infiltration to quantify “leakiness”
 - Tumor grade?
 - Necrosis?
 - Treatment effects?

Diffusion Weighted Imaging

- Water molecules diffuse around during the imaging readout window of 10-100 ms
 - Scale of motion is 1-10 microns \approx size of cells
 - Imaging can be made sensitive to this random diffusive motion (images are darkened where motion is larger)
- Can quantify diffusivity by taking an image without diffusion weighting and taking a separate image with diffusion weighting, then dividing the two:

$$\text{Image(no DWI)} \div \text{Image(with DW)} = e^{b \cdot D}$$

where b is a known factor and D is a coefficient that measures (apparent) diffusivity

- Can thus compute images of ADC from multiple (2+) scans

DWI in Stroke

- ADC decreases in infarcted brain tissue within *minutes* of the vessel blockage
 - Causes thought to include cell swelling shutting down water pores that allow easy H₂O exchange between intra- and extra-cellular spaces
 - Cell swelling also causes reduction in extra-cellular space which has a higher ADC than intra-cellular space
- Stroke damage doesn't show up on T1- or T2-weighted images for 2-3 *days* post-blockage
- DWI is now commonly used to assess region of damage in stroke emergencies
 - And whether to administer TPA (clot dissolving agent with many bad side-effects)

MRI and Acute Stroke

4 hours

T2-wt.



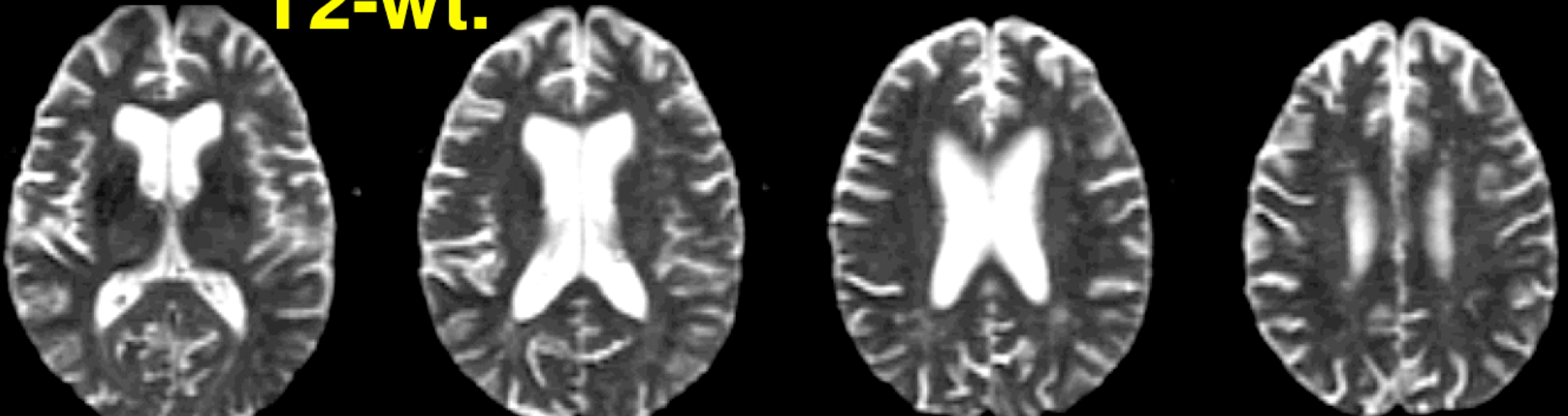

DWI

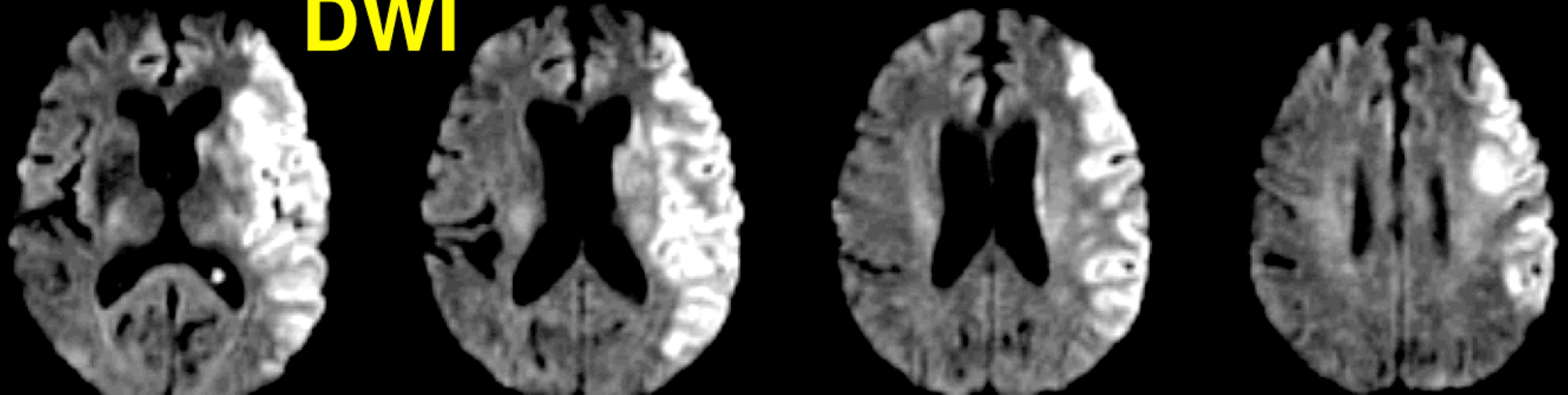

From Mike Mosely (Stanford Radiology)

Diffusion Tensor Imaging

- Diffusive movement of water in brain is not necessarily the same in all directions — not isotropic
- In WM, diffusion transverse to axonal fiber orientation is much slower (3-5 times) than diffusion along fibers
 - This anisotropic diffusion is described mathematically by a *tensor* $\equiv 3 \times 3$ symmetric matrix $\equiv 3$ perpendicular directions with 3 separate diffusion coefficients *D* along each one
- Diffusion weighted MR images can be designed to give more weight to diffusion in some directions than in others
- By acquiring a collection (7+) of images with different directional encodings, can compute the diffusion tensor in each voxel \Rightarrow WM fiber orientation

DTI Results



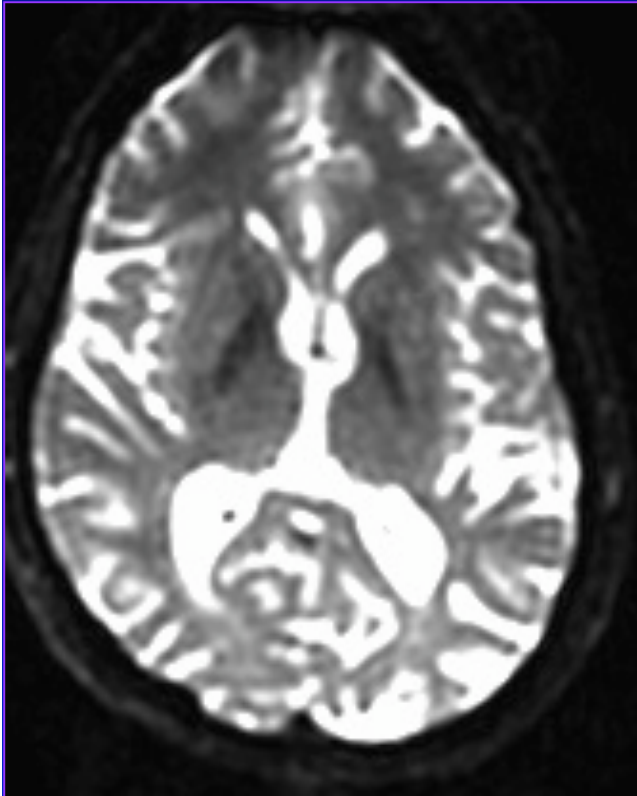

Unweighted
(baseline $b=0$)
image



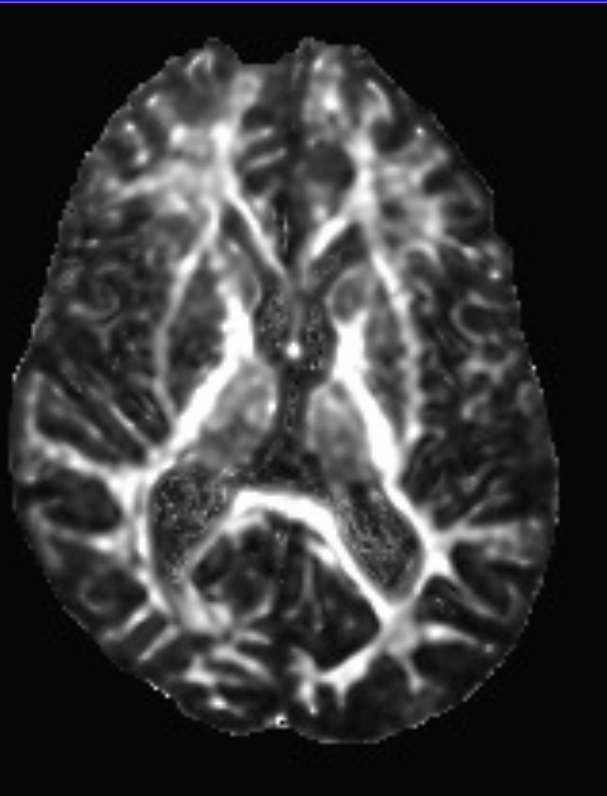

Fractional
Anisotropy (FA):
Measures how much
ADC depends on
direction



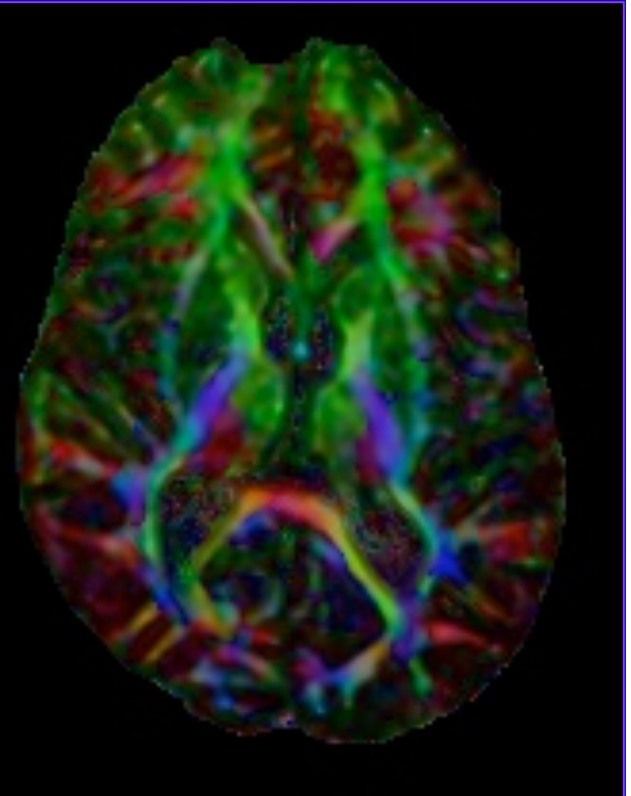

FA Color-coded
for fiber
directionality:
 x = Red y = Green
 z = Blue

Other Types of MR Images

- MR Angiography = designed to enhance arterial blood (moving H₂O) — sometimes with Gd contrast
 - Much more commonly used than MRV
 - Useful in diagnosing blood supply problems
- Magnetization Transfer = designed to indirectly image H in proteins (not normally visible in MRI) via their magnetic effects on magnetized H in water
 - Useful in diagnosing MS and ALS abnormalities in WM
 - Especially when used with Gd contrast agent
 - Possibly useful in detecting Alzheimer's plaques
- Perfusion weighted images = designed to image blood flow into capillaries only
- MRI methodology R&D continues to advance

Functional Brain MRI - 1

- 1991: Discovery that oxygenation fraction of hemoglobin in blood changes *locally* (on the scale of 1-2 mm) about 2 seconds after increased neural activity in the region
- Recall T2*-weighted imaging: sensitive to deoxy-hemoglobin level in veins
 - Arterial blood is normally nearly 100% oxygenated
 - Resting state venous blood is about 50% oxygenated
 - Neural activation *increases* oxygenation state of venous blood (for various complicated reasons)
 - Since deoxy-hemoglobin makes T2*-weighted image darker, neural activation will make image brighter (because have less deoxy-hemoglobin) *locally*

Functional Brain MRI - 2

- FMRI methodology:
 - Scan brain with T2*-weighted sequence every 2-3 seconds
 - Subject performs task in an on/off fashion, as cued by some sort of stimulus (visual, auditory, tactile, ...)
 - Usually gather about 1000 brain volumes at low spatial resolution
 - Images look bad *in space*, but are designed to provide useful information through *time*
 - Analyze data time series to look for up-and-down signals that match the stimulus time series

A single fast (100 ms) 2D image

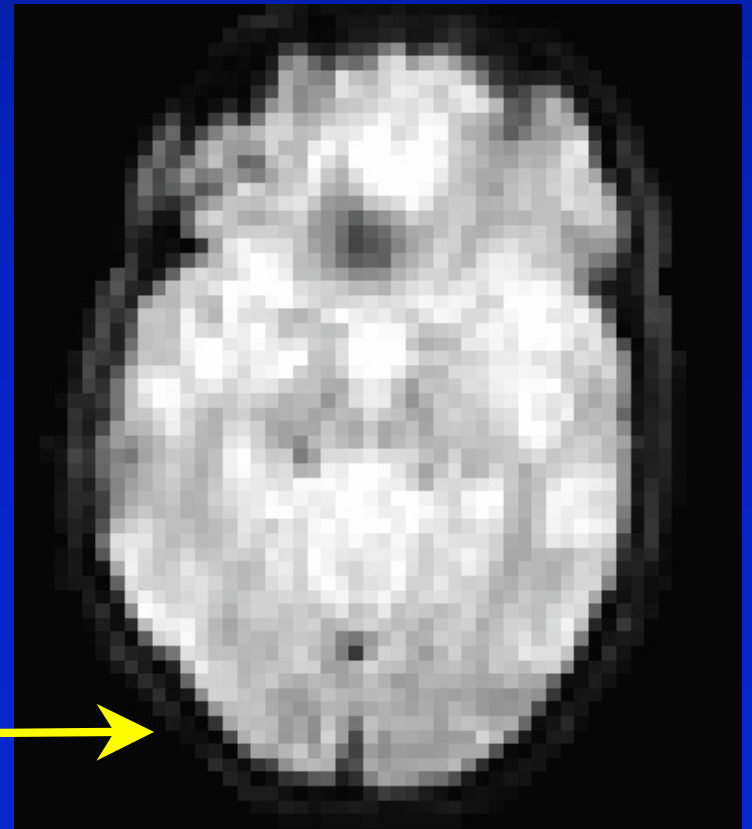

Functional Brain MRI - 3



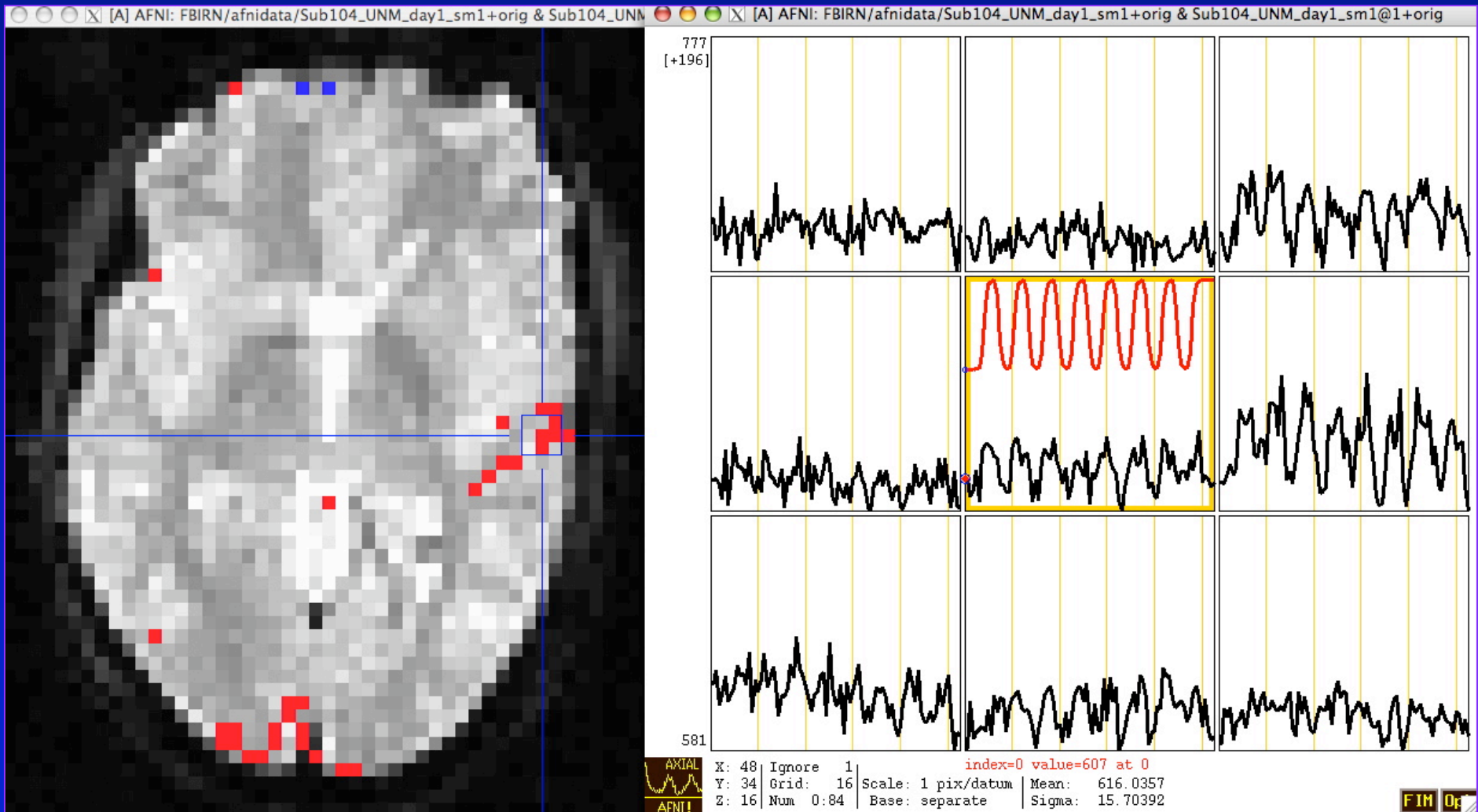

One fast image *and* a 3×3 grid of voxel time series

Brain Activation Map



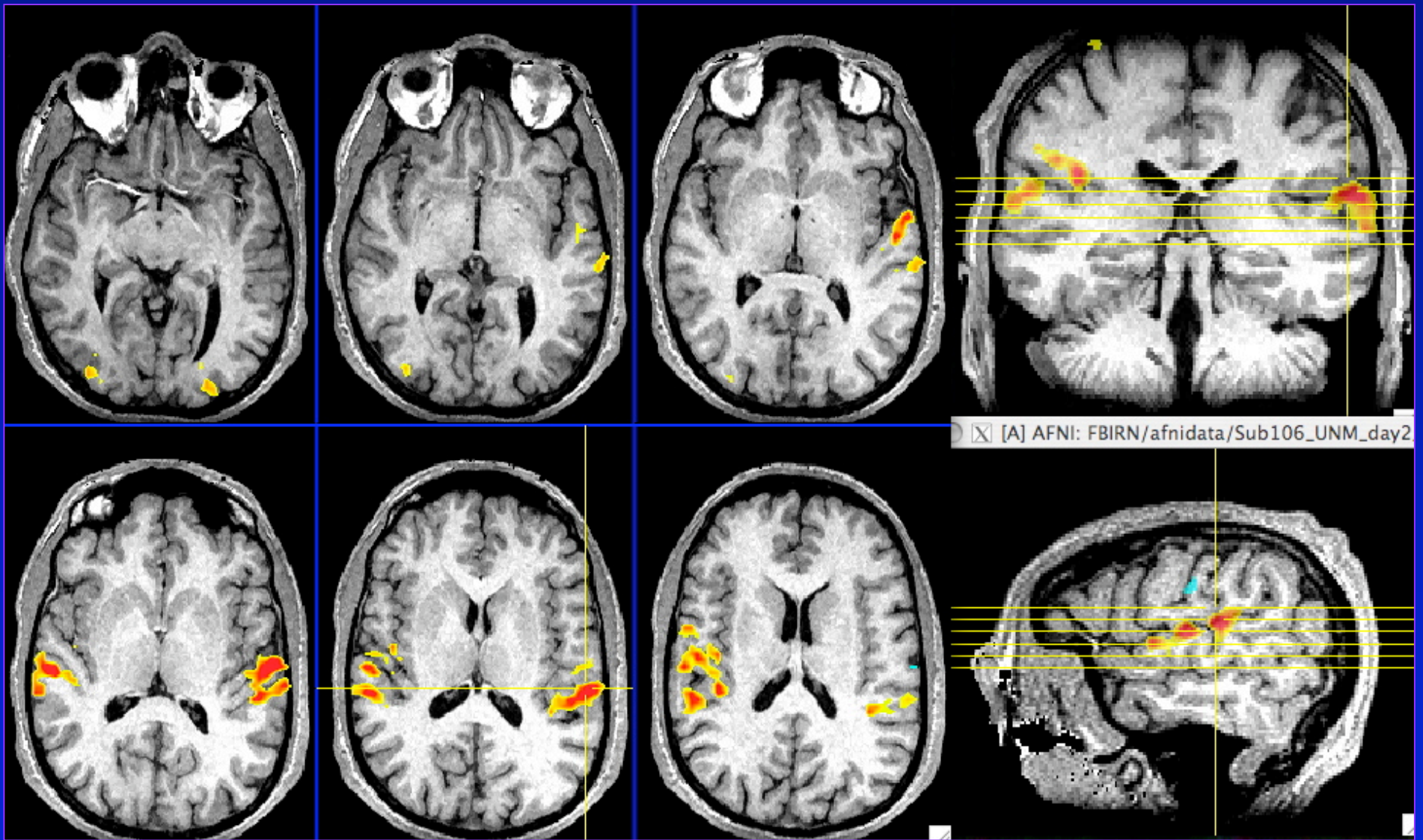

Time series analysis results overlaid on T1-weighted volume

Applications of fMRI

- Clinical (in individuals):
 - Pre-surgical mapping of eloquent cortex to help the surgeon avoid resecting viable tissue
 - Can combine with DTI to help surgeon avoid important white matter bundles (e.g., cortico-spinal tract)
 - Measure hemispheric lateralization of language prior to temporal lobe surgery for drug-resistant epilepsy
- Neuroscience (in groups of subjects):
 - Segregation of brain into separate functional units
 - What *are* the separate functions of the brain pieces-parts?
 - Discover differences in activity between patients and normals (e.g., in schizophrenia)
 - Map functional (i.e., temporal) connectivity
 - vs. anatomical connectivity (e.g., via DTI)

Other Brain Mapping Tools

- Downsides to fMRI:
 - Poor time resolution since we are looking at signal from blood, not directly from neurons
 - Physiological connection between neural activity and hemodynamic signal measured by MRI is complex and poorly understood
- EEG and MEG: signal is from neural electrical activity, so time resolution is great
 - But spatial resolution is bad (and confusing)
- FDG PET: signal is closer to neural metabolism
 - But must give subject radioactive substance — limits repeat studies, etc.
 - Time resolution much worse than fMRI, and space resolution somewhat worse
- Through-the-skull IR: new-ish; hits brain surface region

Digital Brain Atlases

- Attempts to provide *statistical* localization on MRI scans of brain regions determined by post-mortem histology
 - Statistical because each person's brain is different in details
 - Major effort by Zilles' group in Jülich to categorize 10 brains, region by region, using histology
- Also available: Talairach & Tournoux atlas regional boundaries (derived from 1 brain in the 1980s, plus some literature search to clear up ambiguities in the published book) — from Fox's group at UT San Antonio
- These are the two freely available human brain atlas databases now distributed
 - Also are some privately held databases (corporate & academic)

Cyto-architectonic Atlas



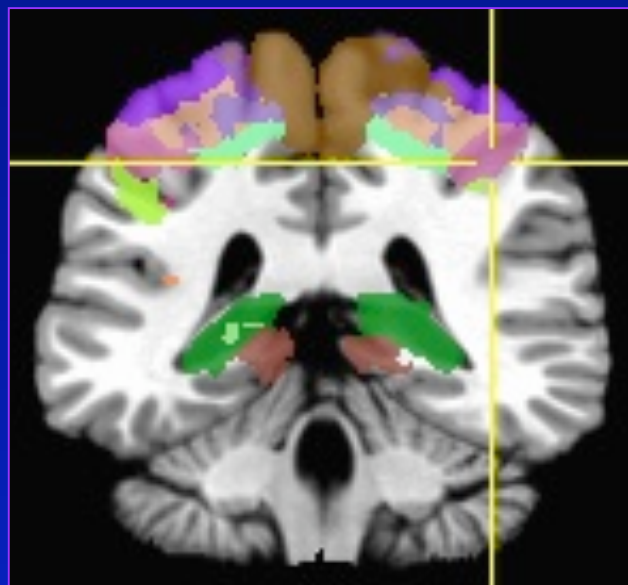

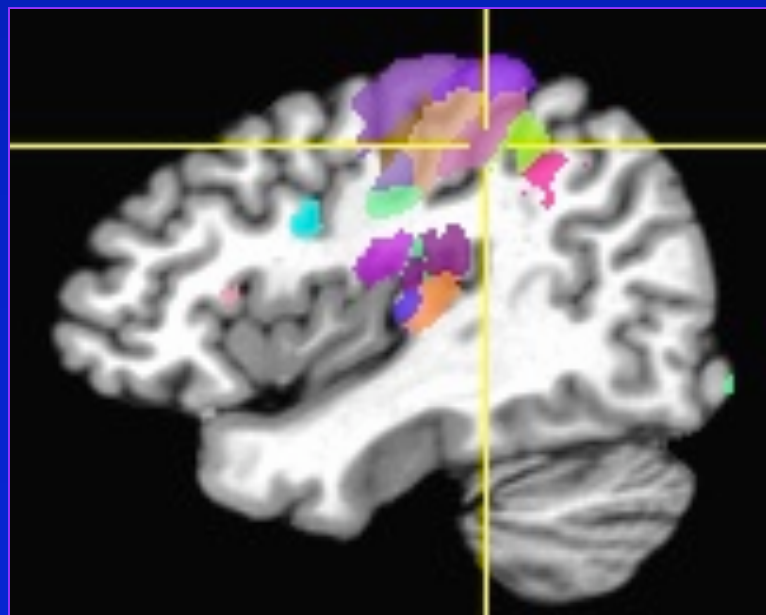

Focus point (LPI)=
 40 mm [R], -35 mm [P], 42 mm [S] {T-T Atlas}
 40 mm [R], -38 mm [P], 44 mm [S] {MNI Brain}
 42 mm [R], -38 mm [P], 51 mm [S] {MNI Anat.}

Atlas TT_Daemon: Talairach-Tournoux Atlas
 Focus point: Right Inferior Parietal Lobule
 -AND- Right Brodmann area 40
 Within 5 mm: Right Supramarginal Gyrus
 Within 6 mm: Right Postcentral Gyrus
 Within 7 mm: Right Brodmann area 2

Atlas CA_N27_MPM: Cytoarch. Max. Prob. Maps (N27)
 Focus point: Area 2
 Within 2 mm: hIP2
 Within 5 mm: Area 3b
 Within 7 mm: Area 3a
 -AND- Area 4p

Atlas CA_N27_ML: Macro Labels (N27)
 Focus point: Right Inferior Parietal Lobule
 Within 1 mm: Right Postcentral Gyrus
 -AND- Right SupraMarginal Gyrus

Atlas CA_N27_PM: Cytoarch. Probabilistic Maps (N27)
 Focus point: hIP2 (p = 0.20)
 -AND- Area 2 (p = 0.80)

Atlas CA_N27_LR: Left/Right (N27)
 Focus point: Right Brain

“Where Am I” Navigation

Statistical Neuroanatomy

- Attempts to summarize and describe populations (and differences between populations) from MRI scans
- Example: Voxel Based Morphometry (VBM)
 - Try to characterize “gray matter density” as a function of location in brain, then map differences between patients and normals, ...
 - Can also be applied to other measures (e.g., FA)
- Example: Cortical thickness maps
 - Extract gray matter cortical ribbon from images and measure thickness at each location
 - Map vs age, disease condition, ...
- Biggest practical issue: ***Spatial Alignment***

VBM in Williams Syndrome



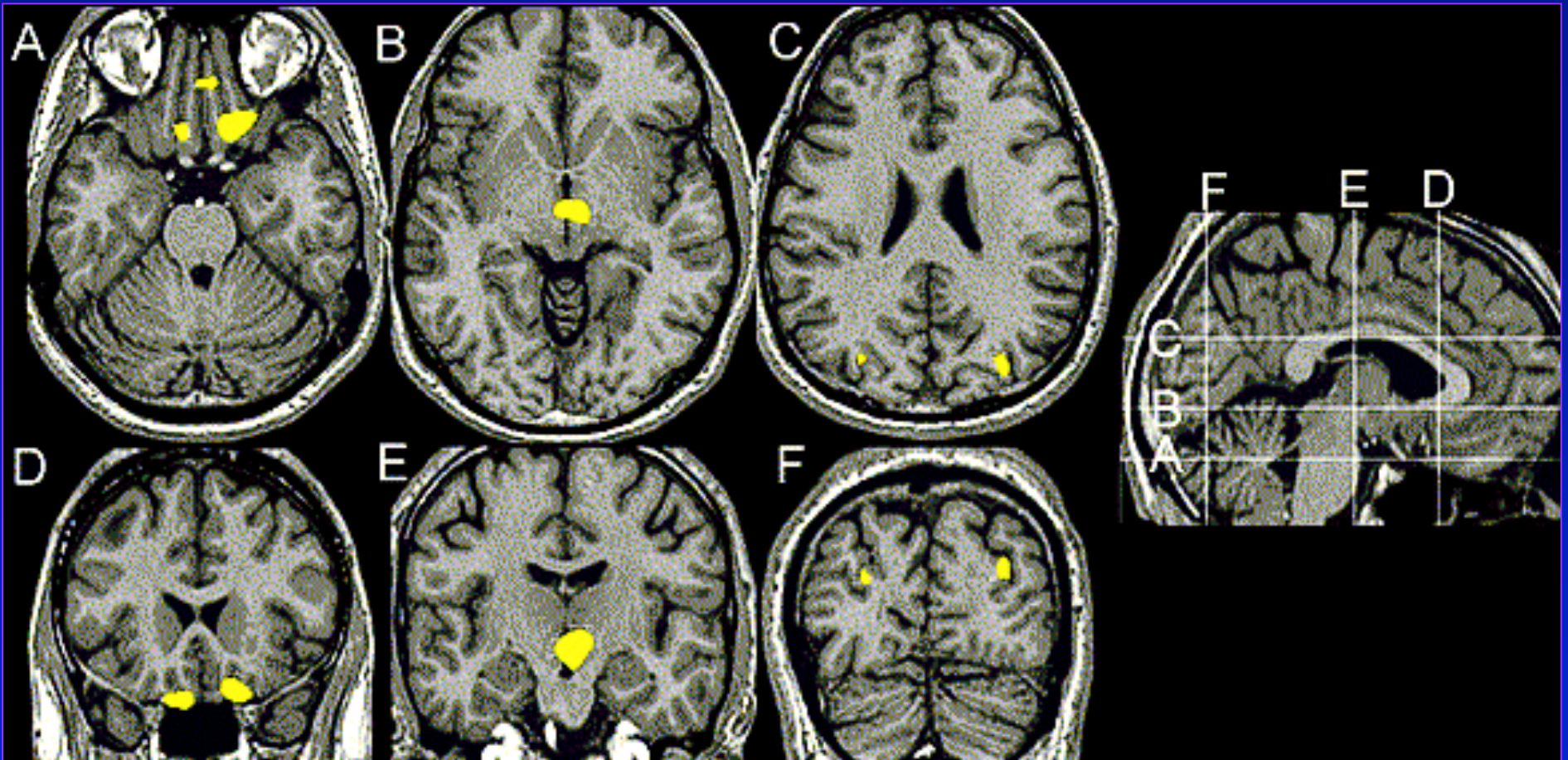

Yellow overlay shows regions with gray matter volume reduction in WS
(13 WS patients vs 11 normals)
From Karen Berman's group in NIMH

The End (almost)

- MRI is:
 - Widely available (9000+ scanners in USA)
 - Harmless to subject *if* proper safety precautions are used
 - Very flexible: can make image intensity (contrast) sensitive to various sub-voxel structures
 - Still advancing in technology and applications
 - Still in a growth phase for brain research
- Limitations on spatial resolution and contrast types are frustrating
 - e.g., little chemical information is available with even the most sophisticated scanning methods
 - Novel contrast agents making some inroads in this direction

Unfair Pop Quiz

- What are these images of?



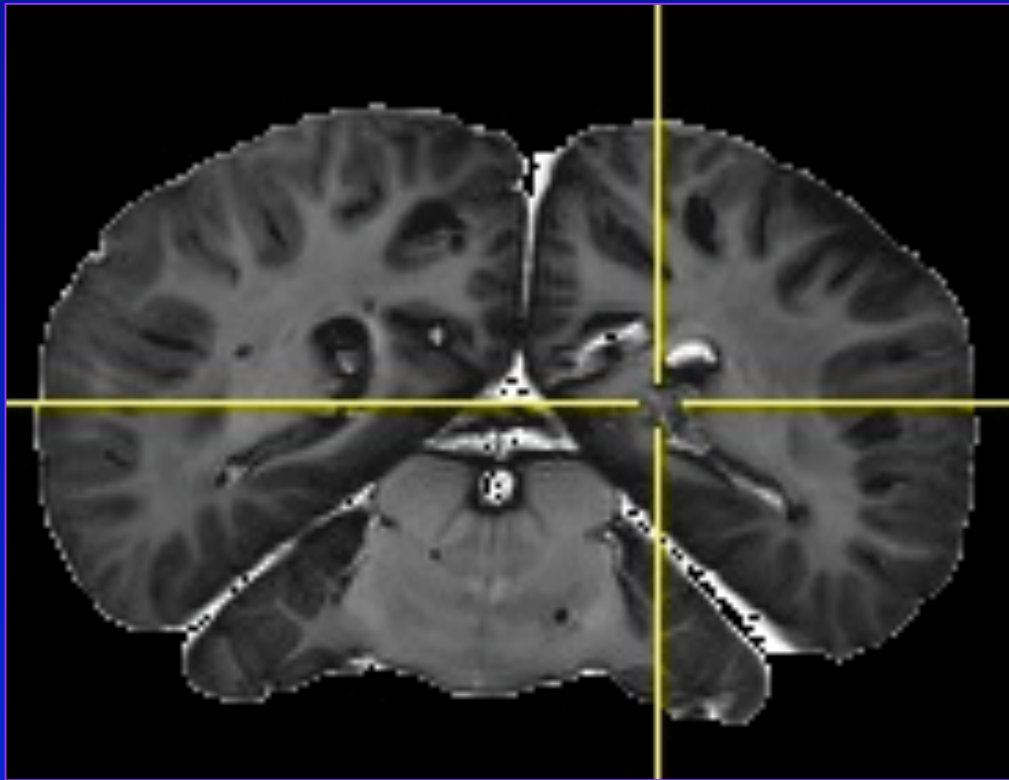

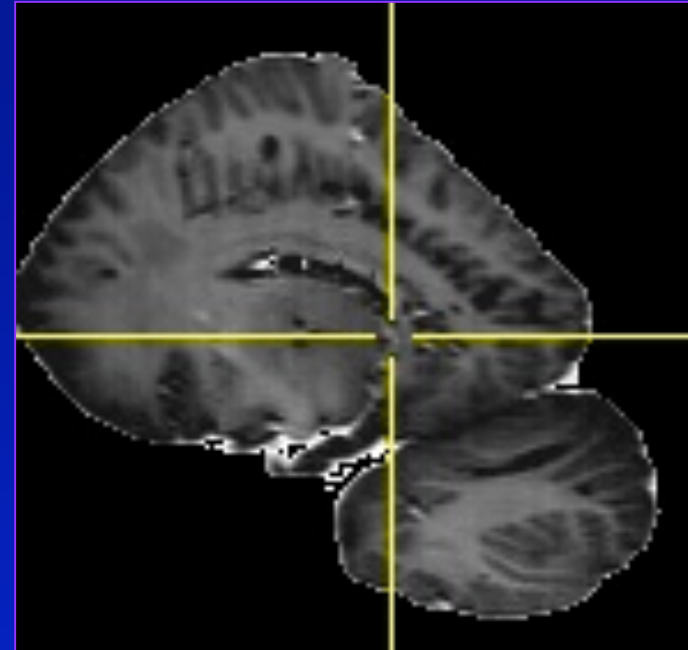

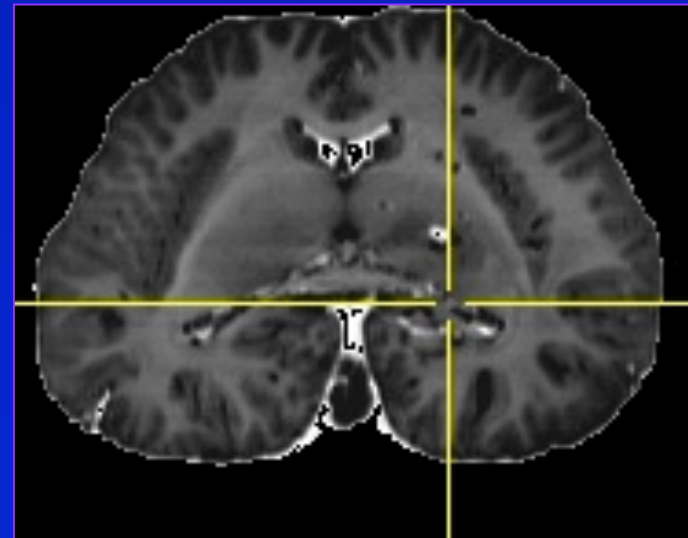

dolphin brain