

## **Multicenter Trials – Cardiac MRI in the Clinical Arena**

### **MR-IMPACT:**

**M**agnetic **R**esonance **I**maging for **M**yocardial **P**erfusion **A**ssessment in **C**oronary **A**rtery Disease **T**rial

Juerg Schwitter, MD, FESC

Cardiology Clinics and Co-Director of Cardiac MR Center, University Hospital Zurich  
Consultant at the Cardiac MR Center, Children's University Hospital, Zurich, Switzerland.

Disclosure: The author is consultant for GE Healthcare and the MR-IMPACT programme. Gd-based contrast media for cardiac perfusion are off-label use in the United States.

### **Myocardial perfusion assessment by CMR**

Contrast media (CM) first-pass techniques are the most commonly used approaches for perfusion-CMR. Alternatively, blood oxygen level dependent (BOLD) techniques and spin-labeling techniques have also been applied to measure myocardial perfusion. The latter two approaches are still in an early experimental stage with rare data in humans and no multicenter data exist. Accordingly, the following description will focus on contrast-enhanced first-pass techniques, and in particular on multicenter results obtained with this technique. Several requirements must be met by this contrast-enhanced first-pass technique in order to generate relevant perfusion information: 1) high temporal resolution of data acquisition (entire data set every 1-2 heart beats) to provide accurate signal intensity – time curves; 2) high spatial resolution in order to differentiate transmural differences in perfusion; 3) adequate cardiac coverage in order to assess extent of disease; 4) CM sensitivity in order to achieve adequate contrast-to-noise (CNR): i.e.  $T_1$  or  $T_2^*$  weighing corresponding to type and dose of CM. These requirements must be met during hyperemic condition which is typically associated with high heart rates. Therefore, these requirements are satisfied with very fast pulse sequences only.

### **Pulse sequences for perfusion-CMR**

In echo-planar or hybrid echo-planar pulse sequences several k lines are acquired following one single rf excitation reducing the TR per k line down to <2ms. Currently, this pulse design represents the method of choice. In order to reduce motion-induced artefacts, the acquisition windows should ideally be fitted into the cardiac cycle in a way to select phases with minimal motion (e.g. into mid-diastole and/or into mid- to end-systole), while optimising the delay time<sup>1</sup>.

In Turbo-Flash (fast low angle shot) pulse sequences the acquisition of each k-line is preceded by an rf excitation, which results in a read-out duration in the order of 350-450ms depending on the number of phase-encoding steps and duration of TR which is typically in the order of several milliseconds.

Steady state free precession sequences yield high signal to noise ratio (SNR) by preservation of magnetization and are therefore of potential benefit. However,

combination with magnetization preparation is not trivial with these sequences<sup>2</sup>. Also, spatial encoding is less time-efficient than with hybrid echo-planar pulse sequences.

Parallel imaging approaches are attractive, since they allow for shortening the acquisition window by a factor of 2-4. However, a disadvantage is its reduced SNR given by the square root of the acceleration factor times the geometry factor. Further studies are needed to determine, whether or not the advantage of a shorter acquisition window, which is likely to reduce motion-induced artefacts, is offset by a reduced SNR.

### ***Magnetization preparation for $T_1$ -shortening CM***

Typically, the read-out is prepared by a 90° saturation pulse with recovery times as short as 100-150 ms. When combined with a hybrid echo-planar pulse sequence the data acquisition window can be as short as 200-300 ms/slice allowing for multislice data acquisition at a high sampling rate, i.e. a complete stack of images is acquired every 1-2 heart beats<sup>1,3</sup>. This preparation scheme has replaced the inversion recovery (IR)-approach at most sites. With the IR-technique the recovery time is set to null the signal of normal myocardium and is typically in the range of 300-400ms. Thus, combining an IR- preparation scheme with a turbo-FLASH readout would result in a total data acquisition window of 650-750ms/slice<sup>4</sup>.

### **Contrast media for perfusion-CMR**

$T_1$ -shortening extravascular Gadolinium-based CM are most commonly used for MR first pass perfusion imaging. These CM are injected as a bolus in a peripheral (antecubital) vein in dosages of 0.025<sup>4</sup> to 0.15<sup>3,5</sup> mmol/kg body weight at rates of 3-8 ml/sec. During CM administration signal intensity changes in the right and left ventricular cavities and finally in the left ventricular myocardium are monitored using one of the above mentioned pulse sequences. The increase in signal during first pass that is achieved in the left ventricular myocardium depends on the dose and dispersion of the CM bolus and also on the type of the pulse sequence. It appears crucial to induce a signal increase that is far higher than the noise floor in the images in order to be able to differentiate normally perfused myocardium from areas of hypoperfusion<sup>6</sup>. From single center<sup>1,6</sup> and multicenter trials<sup>3,7</sup>, there is a trend towards better diagnostic performance at higher doses of CM for stress-only protocols.

Limited data are available for the application of intravascular Gd-based CM for myocardial perfusion imaging<sup>8</sup>. To become an intravascular agent many Gd-ions are bound to larger molecules such as albumin<sup>8</sup> or dendrimers<sup>9</sup>. With these types of CM signal intensity increase in the myocardium is expected to be lower (at a given Gd-ion concentration) since these CM confined to the intravascular space will address fewer protons than an extravascular CM which extravasates from the vascular compartment during first-pass<sup>10,11</sup>. Moreover, perfusion modelling also has to consider water proton exchange between the intra- and extravascular compartment, leakage in territories of ischemia, and vascular architecture (for more details see also reference<sup>12</sup>). As to our knowledge, no multicenter data are available for intravascular CM so far.

## **Stress-only versus stress-rest protocol**

Another open question is relating to the protocol being a stress-only protocol or a stress-rest protocol. In the stress-rest protocol, coronary flow reserve (CFR) is calculated by dividing hyperemic stress perfusion by resting perfusion. This approach therefore, requires parameters which must be linearly related to perfusion over a wide range of flow values covering resting flow (approximately 1ml/min/g) and hyperemic flow (as high as 4-5ml/min/g). Since the upslope is non-linearly related with high flow rates<sup>1,13</sup>, this parameter appears suboptimal for a CFR approach and quantitative perfusion measurements (considering the arterial input function) are most likely the ones that will ultimately fulfill the requirements for the CFR approach. Applying a stress-only protocol appears advantages, since perfusion in myocardial regions supplied by hemodynamically relevant stenoses (blunting hyperemic flow response with resulting perfusion of approximately 1ml/min/g) is compared with normally perfused, i.e. hyperemic myocardium (allowing perfusion in the range of 2-5ml/min/g). Thus, a stress-only protocol differentiates low perfusion (approximately 1ml/min/g or lower in the case of steal) with very high flows, rendering this approach less sensitive for non-linearity. A stress-only protocol in a multicenter design yielded high sensitivities and specificities of 93% and 75%, respectively, for pooled data of groups with 0.1 and 0.15mmol/kg CM<sup>3</sup>. To our knowledge, no multicenter trials are available so far assessing the CFR approach for detection of coronary artery disease (CAD).

In a stress-only approach, a combination with delayed enhancement MR imaging for detection of scar tissue<sup>14,15</sup> appears reasonable in analogy to the stress-injection and rest-injection for re-distribution in SPECT imaging. It would be mentioned here, that both, rest injections of MR and SPECT exploit CM redistribution for viability/scar discrimination (the MR CM redistribute into the interstitial space of scar tissue, while radioactive CM redistribute into viable myocytes resulting in high signal and “cold spots” for scar tissue, respectively).

## **Data analysis**

### **Visual versus quantitative analyses**

To increase reproducibility and reduce observer-dependence semi-automatic or automatic analysis procedures for MR perfusion data sets are preferable over manual analysis approaches. A multicenter study employed a visual reading and interreader agreement was rather poor with kappa-values ranging from 0.30 to 0.35 for doses of 0.10 and 0.15, respectively<sup>5</sup>. In contrast, quantitative analyses yield numbers for perfusion parameters derived from the signal intensity – time curves. These parameters are extracted from the data set manually (with observer-interaction with the data), semiautomatically (with reduced observer-interaction), or fully automatically (eliminating any observer-interaction). It is obvious, that the latter approaches, i.e. semi-automatic or fully automatic analyses, are dependent upon adequate to excellent data quality. While experts can judge image artefacts and “overread” them, such a visual approach or eyeball guessing is traded for considerable reader-variability in relation to degradation of data and level of reader experience. In a multicenter single-vendor study, a semi-automatic quantitative approach was applied (i.e. upslope calculation) which yielded a high kappa-value of 0.73 with an area under the receiver operator characteristics (ROC) curve for detection of CAD of 0.86<sup>3</sup>.

Therefore, for data of adequate quality, a quantitative approach involving a semi-automatic or automatic data extraction, would be clearly advantageous.

The extracted parameters then are either linked to tissue perfusion or represent perfusion in absolute units of ml/min/g tissue. The upslope parameter proposed more than 10 years ago<sup>16</sup> yielded good results in single center<sup>1</sup> and multicenter trials<sup>3</sup> so far. Nevertheless, considerable efforts are still needed to clarify the question, which perfusion-linked parameters finally will yield best performance for the detection of CAD. For the performance of absolute perfusion measurements no multicenter data are available so far.

### **Data analysis:**



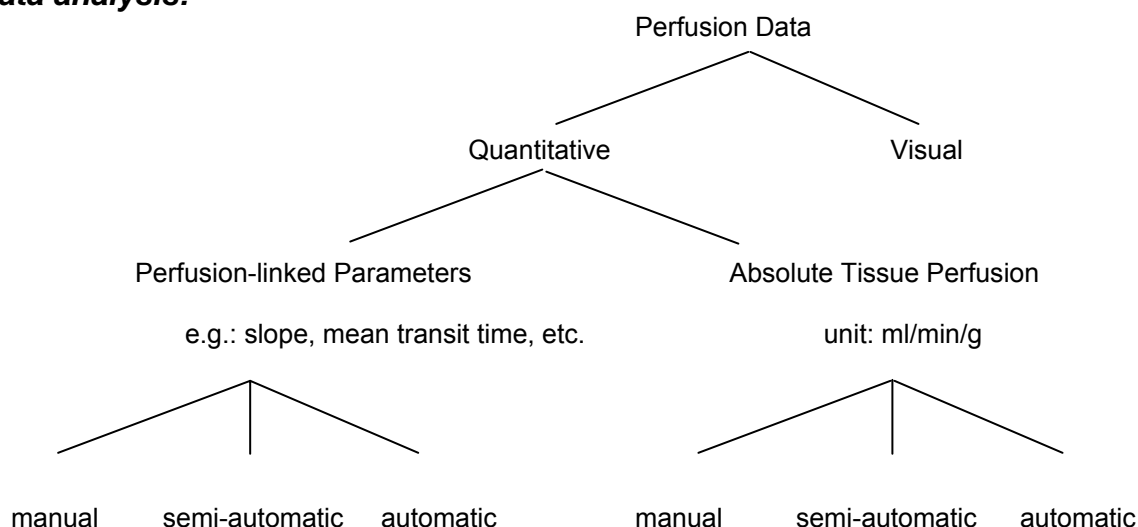

### **Diagnostic performance of MR perfusion imaging:**

A study published by our institution<sup>1</sup> using a multislice approach and a peripheral injection of a Gadolinium-based CM yielded a sensitivity and specificity of 91% and 94%, respectively, for detection of patients with hemodynamically significant coronary artery stenoses defined as reduced CFR by <sup>13</sup>N-ammonia PET. Sensitivity and specificity for detection of morphologically defined CAD ( $\geq 1$  coronary artery with  $\geq 50\%$  diameter stenosis in quantitative coronary angiography) were 87% and 85%, respectively (area under the ROC curve: 0.91). These single center results were recently confirmed by a multi-center trial applying a visual reading<sup>5</sup>. Another approach evaluated the potential of semi-automatic analysis of perfusion data for detection of CAD defined as  $\geq 50\%$  diameter stenosis on quantitative coronary angiography<sup>3</sup>. In this multicenter study the slope of the signal intensity – time curve as a perfusion-linked parameter was analyzed and a sensitivity and specificity of 93% and 75% was achieved, respectively, with an area under the ROC curve of 0.88, confirming the slope results of the single center study presented earlier (area under the ROC curve: 0.91<sup>1</sup>).

Even larger multi-vendor multi-center Phase II and III clinical trials are currently ongoing. One of these is known as the **MR-IMPACT** programme (**M**agnetic **R**esonance **I**maging for **M**yocardial **P**erfusion **A**ssessment in **C**oronary Artery Disease **T**rial). The phase II (dose finding) study of MR-IMPACT involving 234 patients studied in 18 centers world-wide has recently been finalized and was

presented at the Annual Meeting of the European Society of Cardiology, Stockholm, 2005. It could confirm single-center and single-vendor multi-center trials, and in particular yielded results superior to SPECT imaging<sup>7</sup>. Detailed results of MR-IMPACT are currently in preparation for publication.

### **Future perspectives and clinical implications**

As demonstrated by a substantial number of single center studies and recently by large multicenter studies, perfusion-CMR may become a first-line modality in the work-up of patients with known or suspected CAD in the near future. Moreover, multicenter trials ongoing and in preparation will address some remaining issues such as the type of the imaging protocol (stress-only versus stress-rest protocols), data analysis, quality criteria, and others. In experienced centers, perfusion-CMR can be recommended as an alternative to SPECT imaging for the detection of CAD. In patients with wall motion abnormalities, the combined approach of perfusion-CMR and late-enhancement CMR appears particularly attractive for a comprehensive work-up of cardiac patients.

### **References:**

1. Schwitter J, Nanz D, Kneifel S, Bertschinger K, Buchi M, Knusel PR, Marincek B, Luscher TF, von Schulthess GK. Assessment of myocardial perfusion in coronary artery disease by magnetic resonance: a comparison with positron emission tomography and coronary angiography. *Circulation*. 2001;103:2230-5.
2. Klocke FJ, Simonetti OP, Judd RM, Kim RJ, Harris KR, Hedjbeli S, Fieno DS, Miller S, Chen V, Parker MA. Limits of detection of regional differences in vasodilated flow in viable myocardium by first-pass magnetic resonance perfusion imaging. *Circulation*. 2001;104:2412-6.
3. Giang T, Nanz D, Coulden R, Friedrich M, Graves M, Al-Saadi N, Lüscher T, von Schulthess G, Schwitter J. Detection of Coronary Artery Disease by Magnetic Resonance Myocardial Perfusion Imaging with Various Contrast Medium Doses: First European Multicenter Experienc. *Eur Heart J*. 2004;25:1657-65.
4. Al-Saadi N, Nagel E, Gross M, Bornstedt A, Schnackenburg B, Klein C, Klimek W, Oswald H, Fleck E. Noninvasive detection of myocardial ischemia from perfusion reserve based on cardiovascular magnetic resonance. *Circulation*. 2000;101:1379-83.
5. Wolff S, Schwitter J, Coulden R, Friedrich M, Bluemke D, Biedermann R, Martin E, Lansky A, Kashanian F, Foo T, Licato P, Comeau C. Myocardial First-Pass Perfusion Magnetic Resonance Imaging: A Multicenter Dose-Ranging Study. *Circulation*. 2004;110:732-37.
6. Bertschinger KM, Nanz D, Buechi M, Luescher TF, Marincek B, von Schulthess GK, Schwitter J. Magnetic resonance myocardial first-pass

perfusion imaging: parameter optimization for signal response and cardiac coverage. *J Magn Reson Imaging*. 2001;14:556-62.

7. Schwitter J, Bauer W, van Rossum A, Lombardi M, Al-Saadi N, Ahlstrom H, Dill T, Larsson HB, Flamm S, Marquardt M, Johansson L. MR-IMPACT: Comparison of myocardial perfusion imaging with single photon emission computed tomography in known or suspected coronary artery disease: A multicentre, multivendor dose finding study. *Eur H J*. 2005;Clinical Trial Update; abstract.
8. Kraitichman DL, Chin BB, Heldman AW, Solaiyappan M, Bluemke DA. MRI detection of myocardial perfusion defects due to coronary artery stenosis with MS-325. *J Magn Reson Imaging*. 2002;15:149-58.
9. Wilke N, Kroll K, Merkle H, Wang Y, Ishibashi Y, Xu Y, Zhang J, Jerosch Herold M, Muhler A, Stillman AE, et al. Regional myocardial blood volume and flow: first-pass MR imaging with polylysine-Gd-DTPA. *J Magn Reson Imaging*. 1995;5:227-37.
10. Judd RM, Reeder SB, May Newman K. Effects of water exchange on the measurement of myocardial perfusion using paramagnetic contrast agents. *Magn Reson Med*. 1999;41:334-42.
11. Wendland MF, Saeed M, Yu KK, Roberts TP, Lauerma K, Derugin N, Varadarajan J, Watson AD, Higgins CB. Inversion recovery EPI of bolus transit in rat myocardium using intravascular and extravascular gadolinium-based MR contrast media: dose effects on peak signal enhancement. *Magn Reson Med*. 1994;32:319-29.
12. Schwitter J. Myocardial Perfusion in Ischemic Heart Disease. In: Higgins CB, de Roos, A., ed. *MRI and CT of the Cardiovascular Systeme*. Second Edition ed: Lippincott Williams and Wilkins; 2005.
13. Christian TF, Rettmann DW, Aletras AH, Liao SL, Taylor JL, Balaban RS, Arai AE. Absolute myocardial perfusion in canines measured by using dual-bolus first-pass MR imaging. *Radiology*. 2004;232:677-84.
14. Kim RJ, Wu E, Rafael A, Chen EL, Parker MA, Simonetti O, Klocke FJ, Bonow RO, Judd RM. The use of contrast-enhanced magnetic resonance imaging to identify reversible myocardial dysfunction. *N Engl J Med*. 2000;343:1445-53.
15. Knuesel PR, Nanz D, Wyss C, Buechi M, Kaufmann PA, von Schulthess GK, Luscher TF, Schwitter J. Characterization of dysfunctional myocardium by positron emission tomography and magnetic resonance: relation to functional outcome after revascularization. *Circulation*. 2003;108:1095-100.
16. Eichenberger AC, Schuiki E, Kochli VD, Amann FW, McKinnon GC, von Schulthess GK. Ischemic heart disease: assessment with gadolinium-enhanced ultrafast MR imaging and dipyridamole stress. *J Magn Reson Imaging*. 1994;4:425-31.